

Shoulder Injuries in the Industrial Athlete

*New Frontiers: Transition Support and
Achieving Mission Success*

2009 NASA Occupational Health Meeting

Thursday July 16, 2009

Robert J. Dimeff, MD
Director of PCSM
Director of Education



Shoulder Injuries in the Industrial Athlete

Objectives

- Locate important anatomic landmarks
- Know important history questions to assist in the evaluation of shoulder injuries
- Perform an appropriate shoulder exam
- Review common overuse and traumatic shoulder injuries
- Be able to treat common shoulder disorders

Shoulder Injuries in the Industrial Athlete

- Anatomy
- Biomechanics
- History
- Examination
- Common Injuries



Shoulder Injuries in the Industrial Athlete

- Anatomy
- Biomechanics
- History
- Examination
- Common Injuries



Shoulder Anatomy

- Bones
- Joints and Ligaments
- Muscles
- Neurovascular
- Bursae



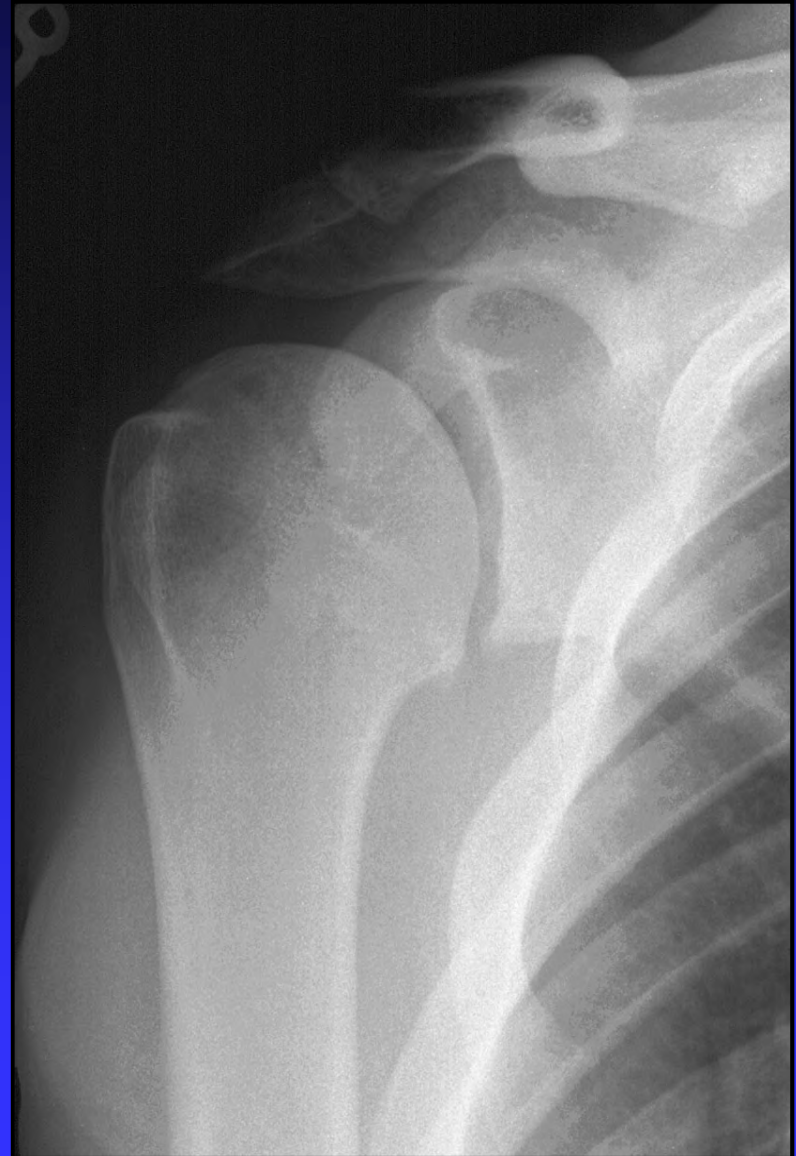

Bones

Clavicle

- S shaped
- Only bone to connect arm to axial skeleton
- Medial tubular/sternum
- Lateral flat/acromium
- Rotates along long axis
- Stabilize, protect plexus



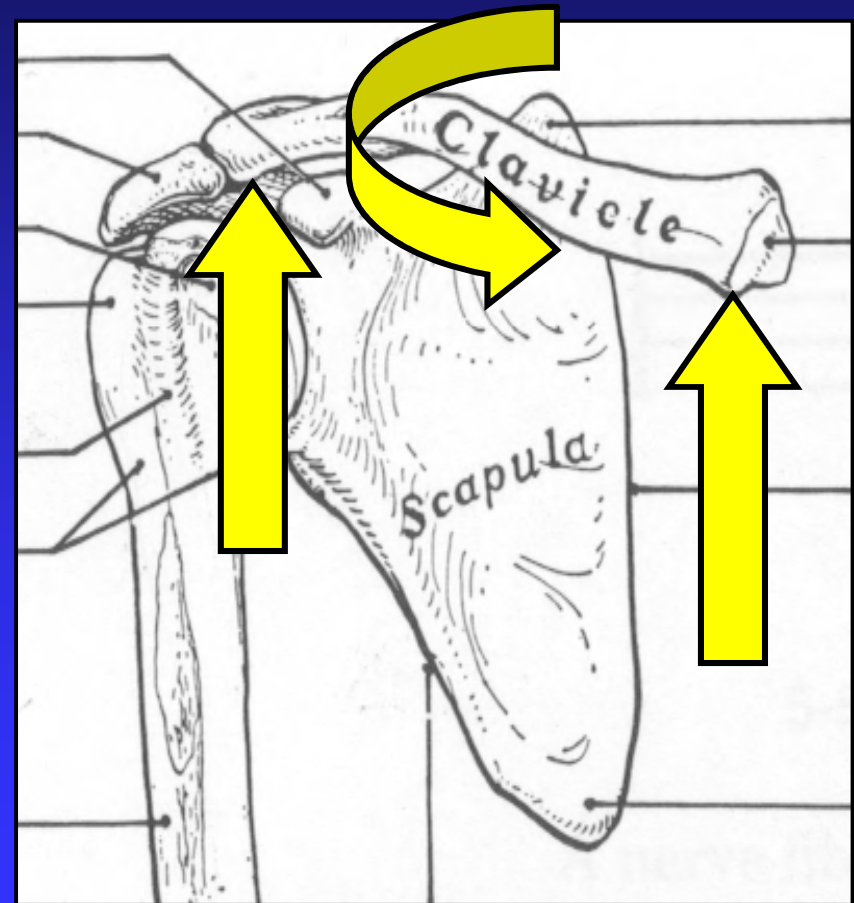

Bones

Proximal Humerus

- Spherical
- 130° inclination
- 30° retroversion
- 1/3 articular cartilage
- Greater and lesser tuberosities
- Intertubercular groove



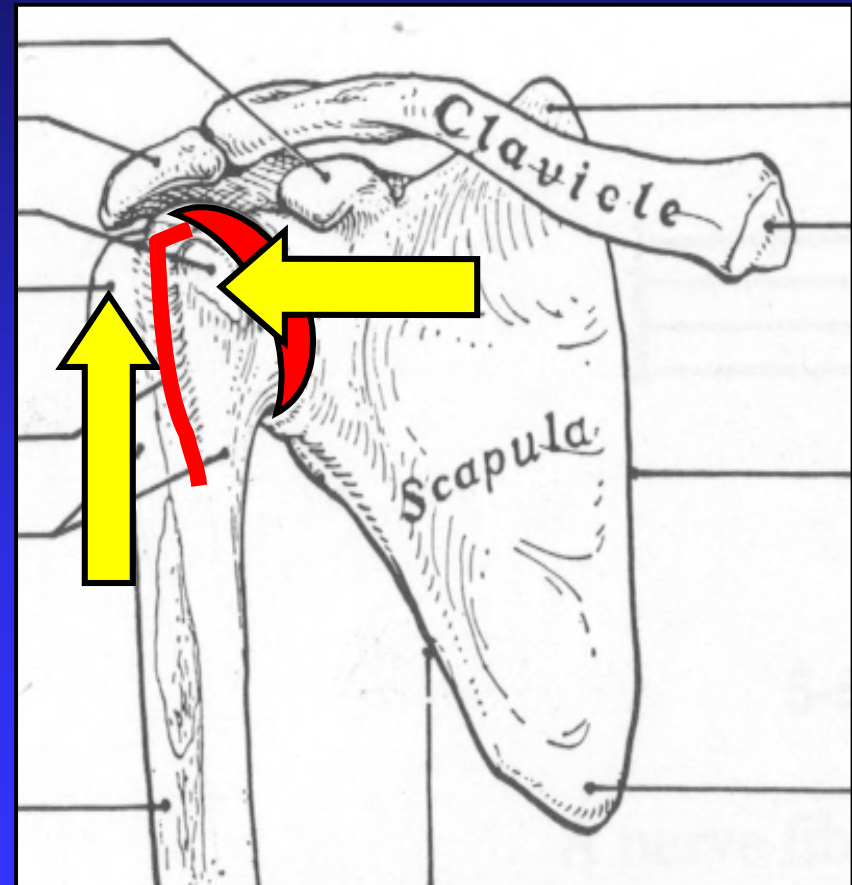

Bones

Scapula

- Body
- Spine
- Scapular neck
- Coracoid process
- Glenoid fossa
- Acromium



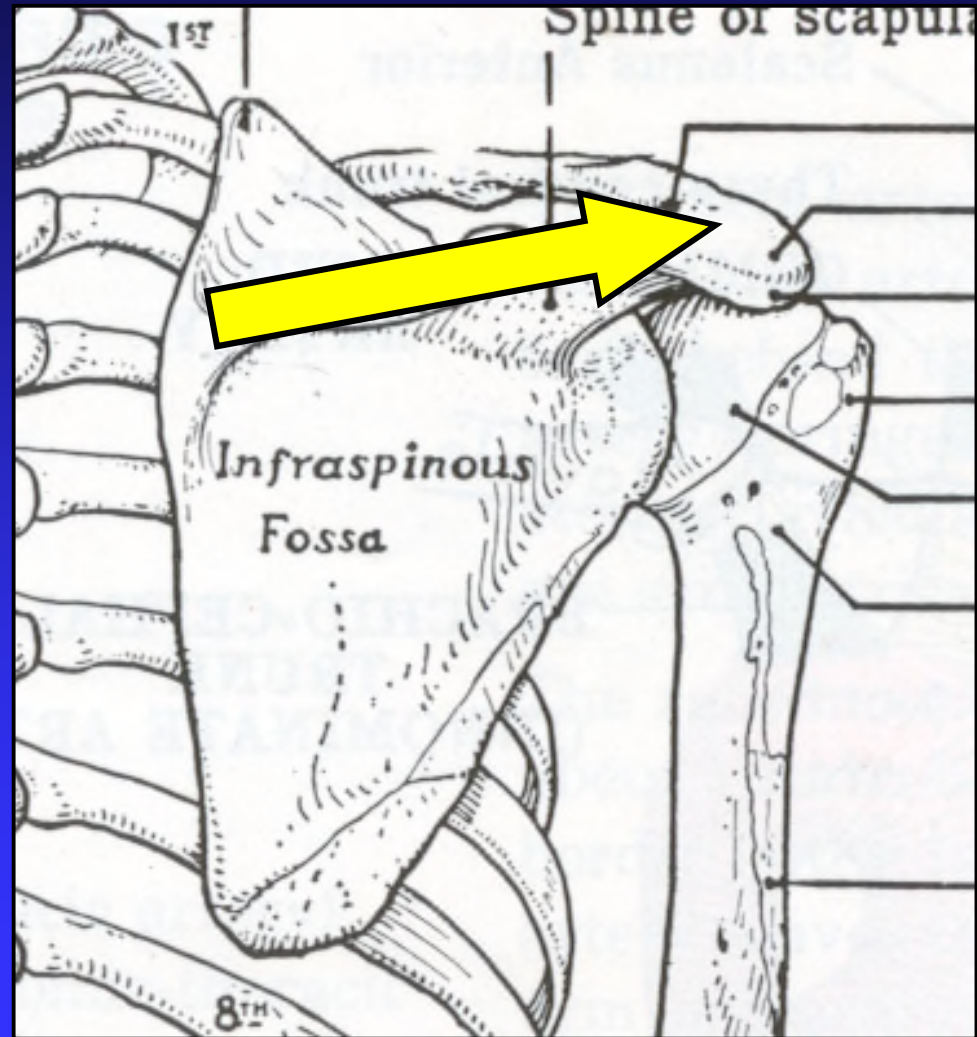

Bones

Scapula

- Body
- Spine
- Scapular neck
- Coracoid process
- Glenoid fossa
- Acromium



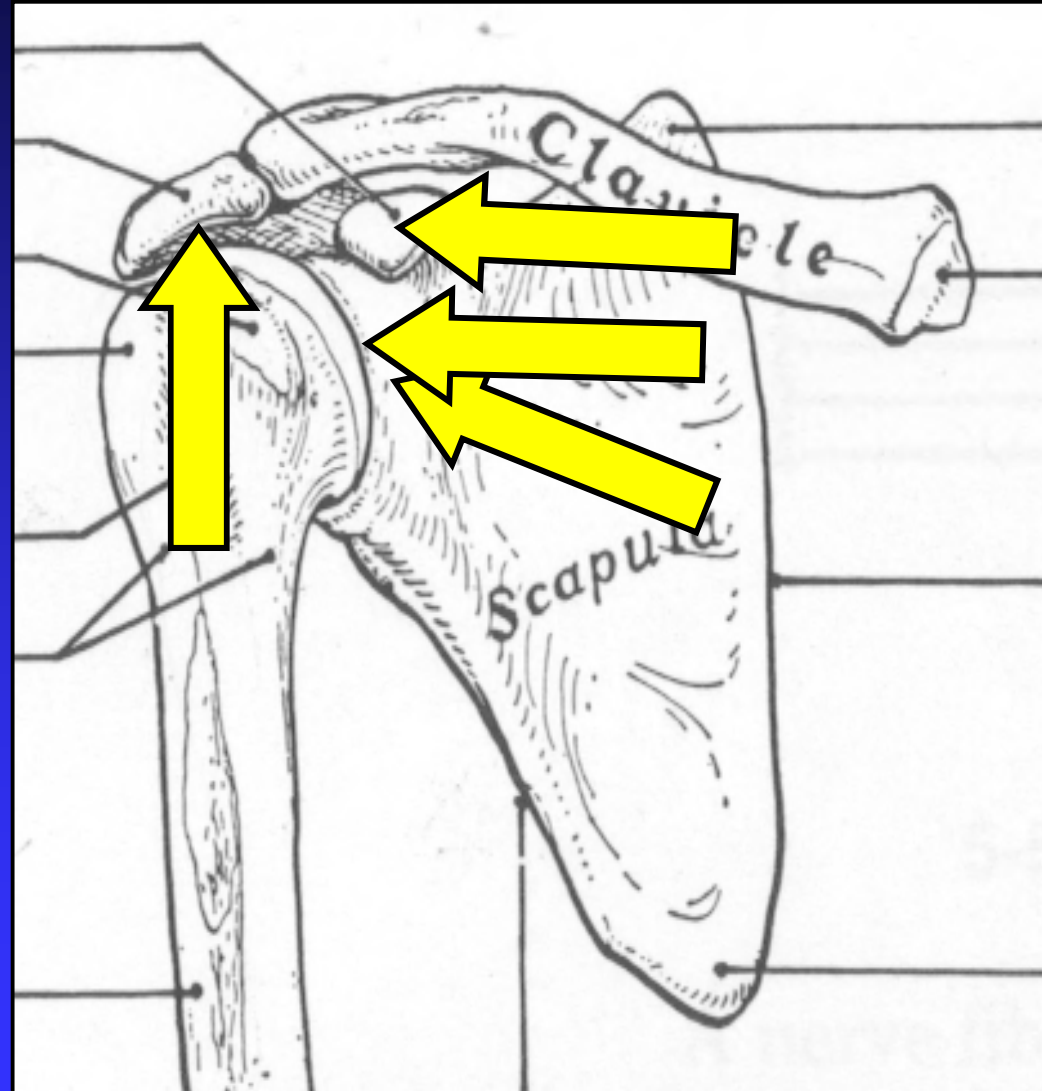

Bones

Scapula

- Body
- Spine
- Scapular neck
- Coracoid process
- Glenoid fossa
- Acromium



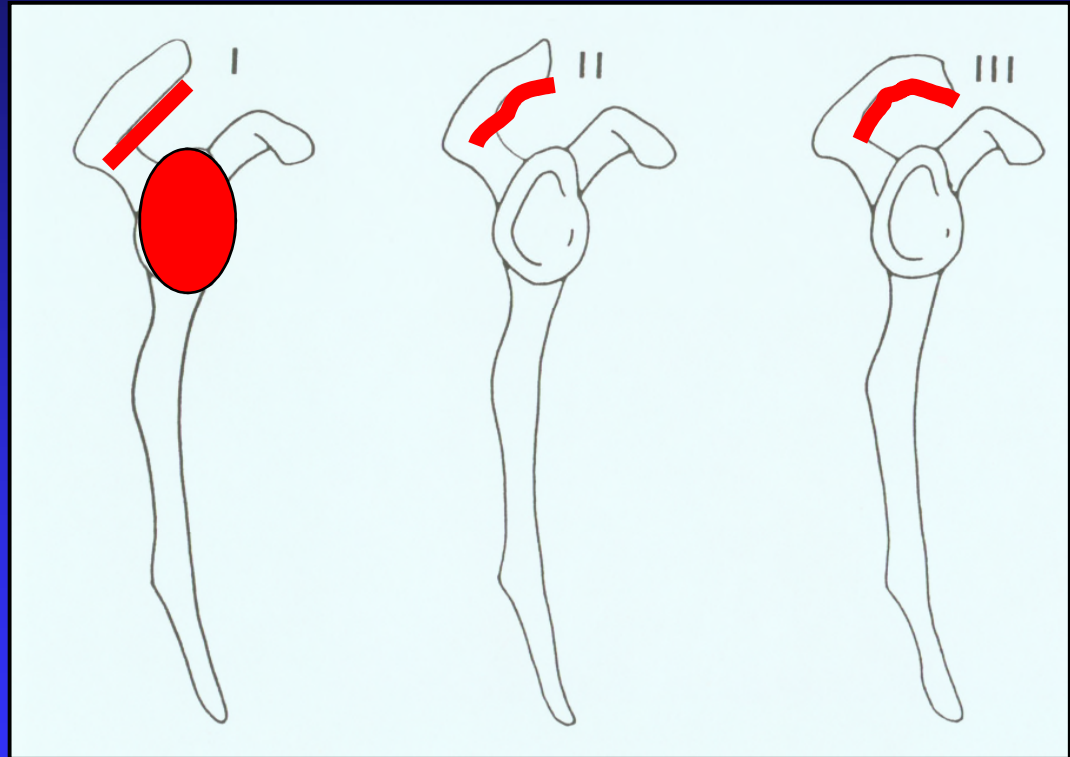

Joints and Ligaments

Sternoclavicular joint

- Only joint to connect arm to axial skeleton

- Unstable ball and socket

- 1st rib cartilage

- 35° elevation

- 50° rotation



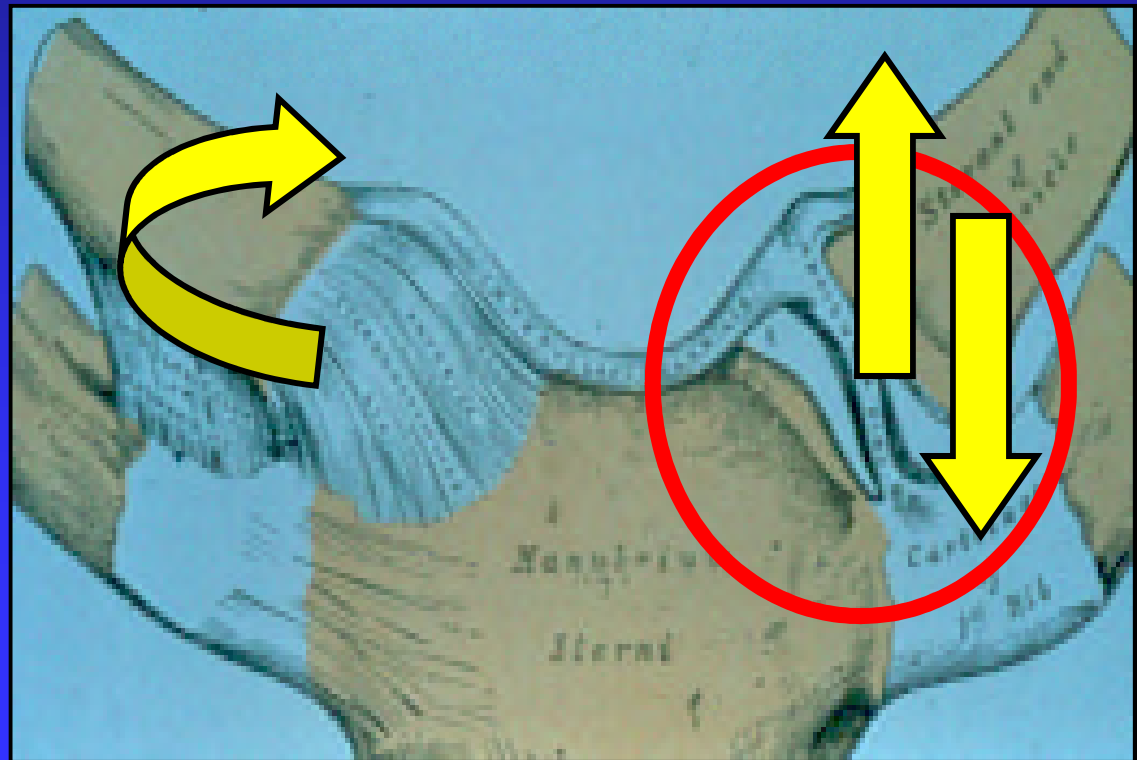

Joints and Ligaments

Sternoclavicular joint

- Intraarticular disc
- Ligaments
 - ◆ costoclavicular
 - ◆ interclavicular
 - ◆ sternoclavicular



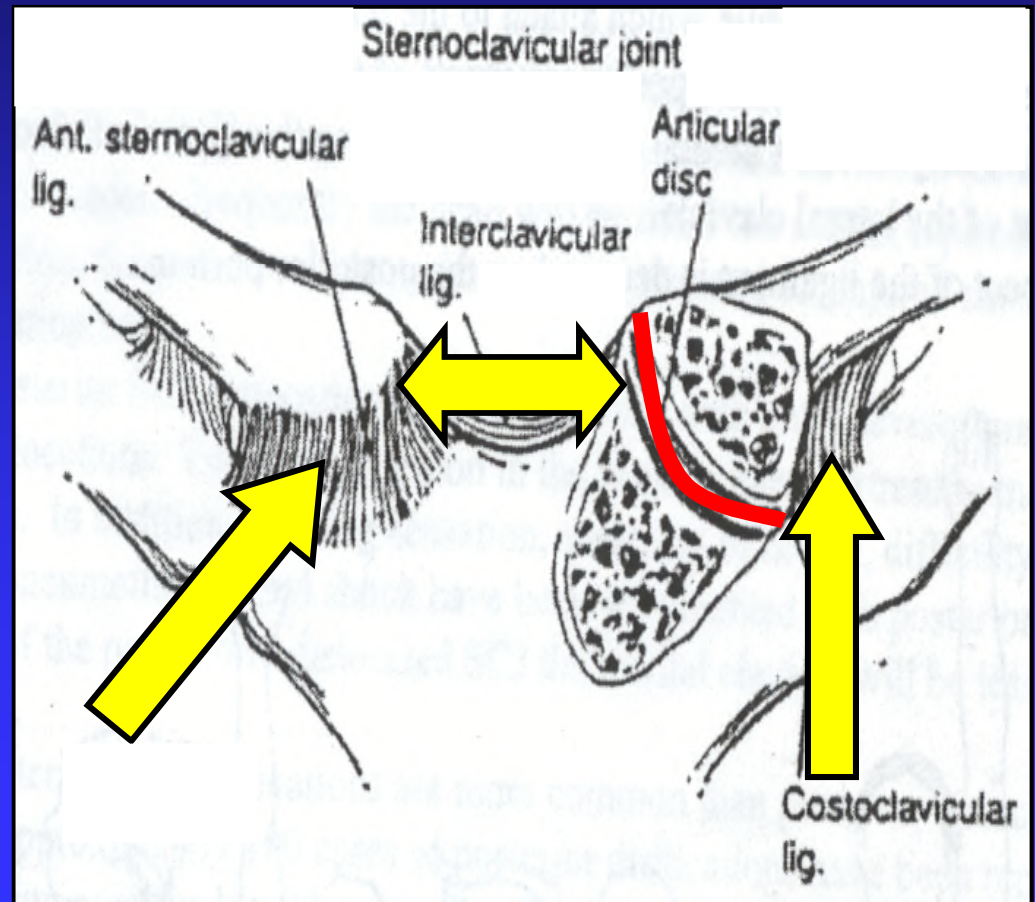

Joints and Ligaments

Acromioclavicular joint

- Only connection of clavicle to scapula
- Hyaline becomes fibrocartilage with aging
- Intraarticular disc
- 40° of rotation
- Transmit forces from extremity to axis



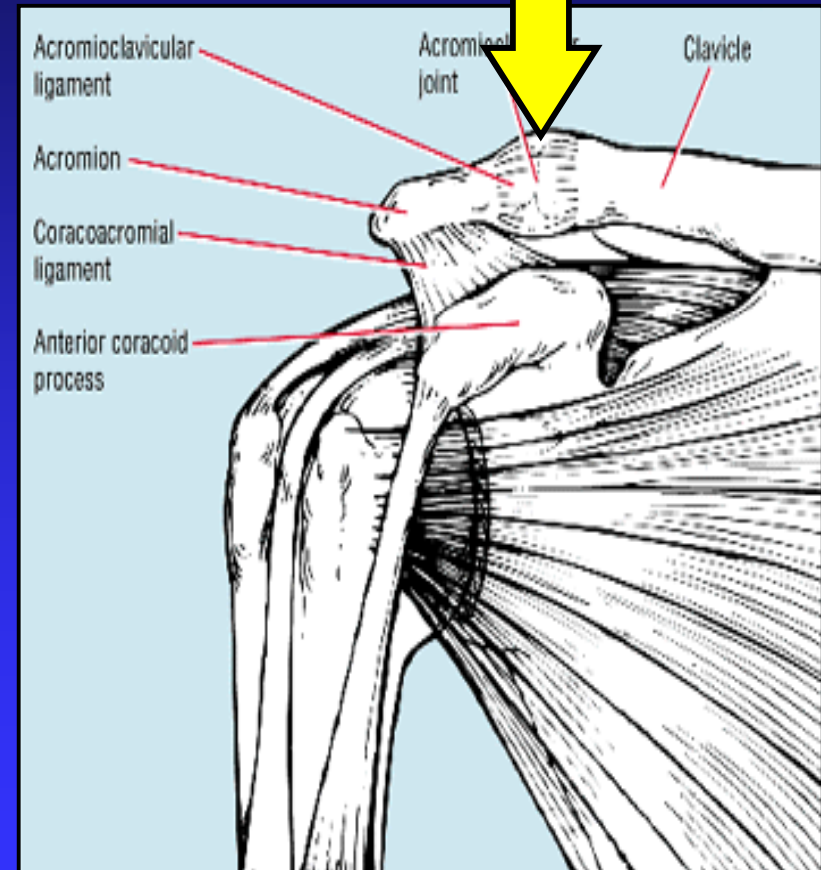

Joints and Ligaments

Acromioclavicular joint

- AC ligaments
 - ◆ AP stability
 - ◆ axial distraction
- Coracoclavicular lig
 - ◆ Trapezoid-anterior scapular rotation
 - ◆ Conoid-posterior scapular rotation



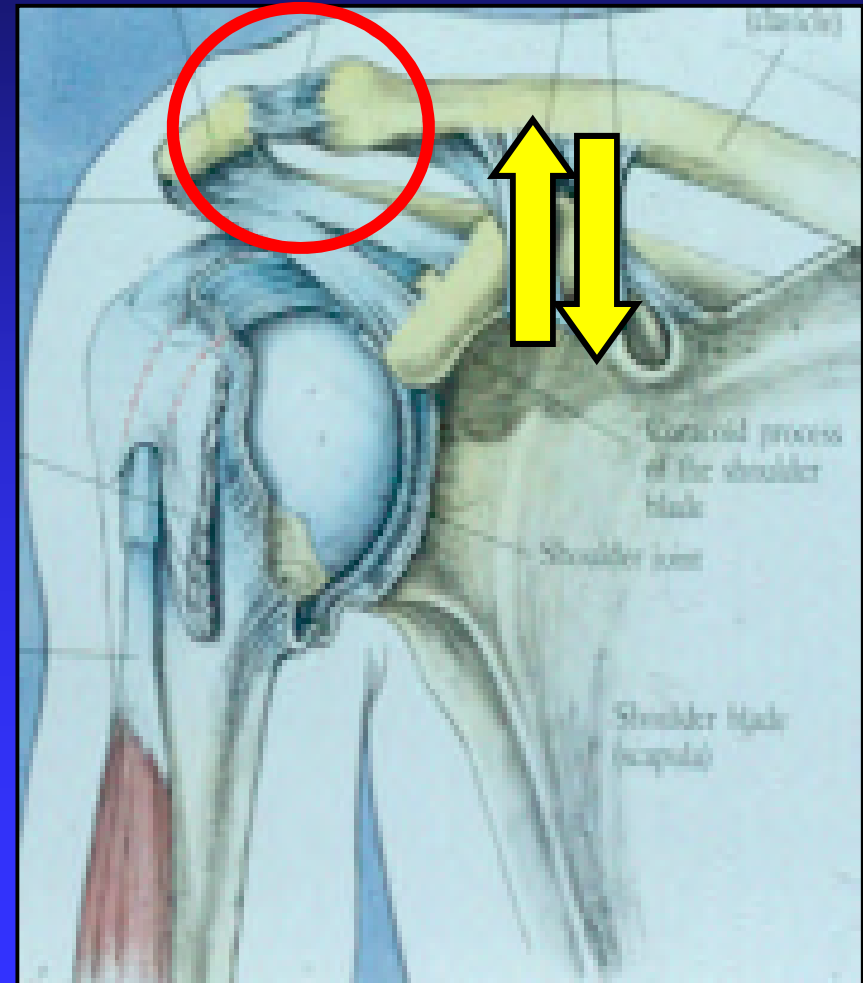

Joints and Ligaments

Glenohumeral joint

- Great mobility
- Poor stability
- .3mm superior/inferior translation
- 5mm anterior/posterior translation



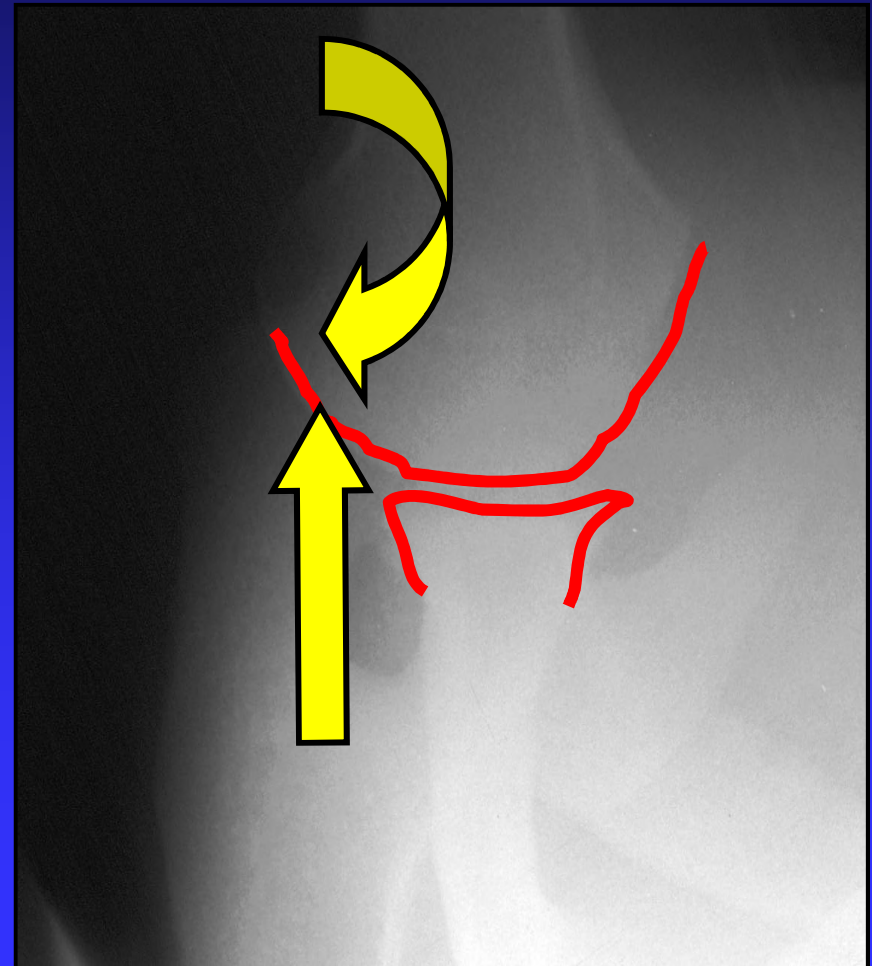

Joints and Ligaments

Glenohumeral joint

- Glenoid
 - ◆ Peripheral cartilage
- Labrum
 - ◆ Fibrocartilage
 - ◆ Thick periphery
 - ◆ GH lig and biceps tendon



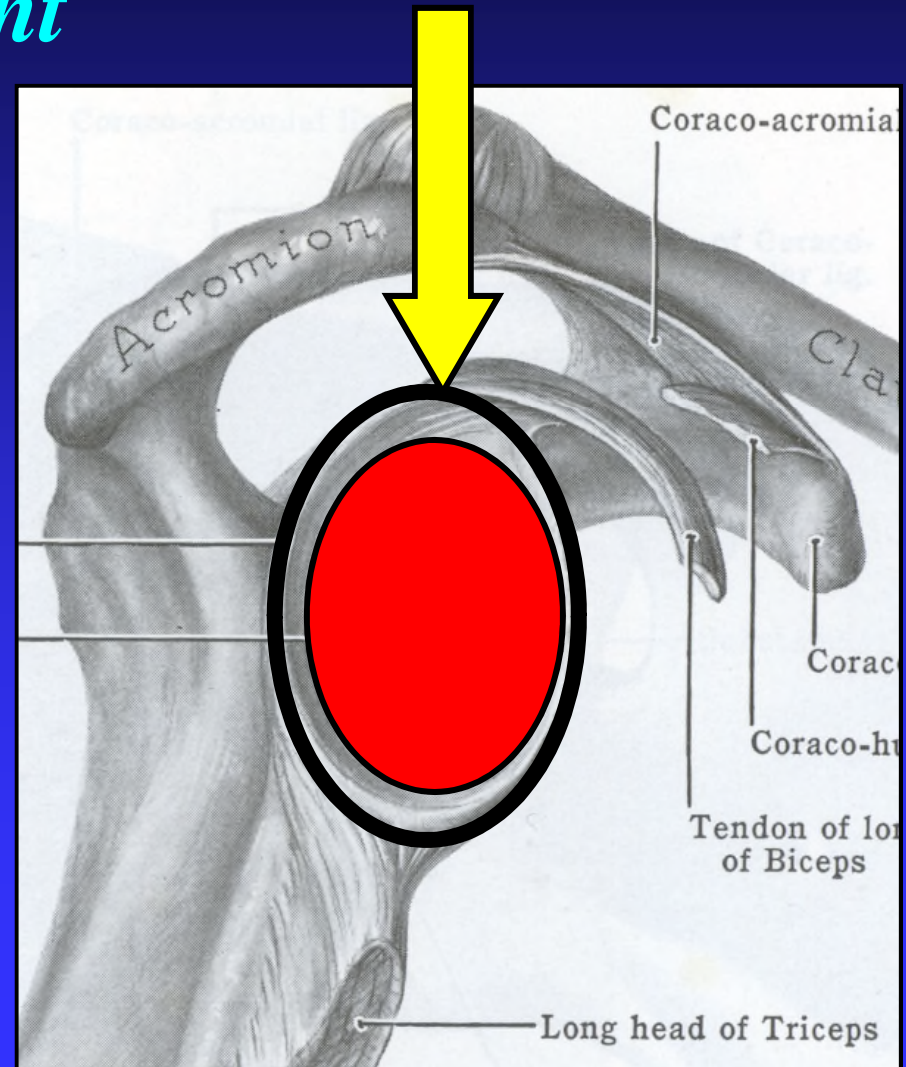

Joints and Ligaments

Glenohumeral joint

- GH capsule
 - ◆ Twice SA humeral head
 - ◆ Synovial lining
 - ◆ Minimal fluid
 - ◆ Negative intraarticular pressure
 - ◆ Check rein

Joints and Ligaments

Glenohumeral joint

- GH ligaments
 - ◆ Collagen thickening
 - ◆ Superior
 - ◆ Middle
 - ◆ Inferior
 - ◆ Static stability
 - ◆ Primary stabilizer at extremes of motion

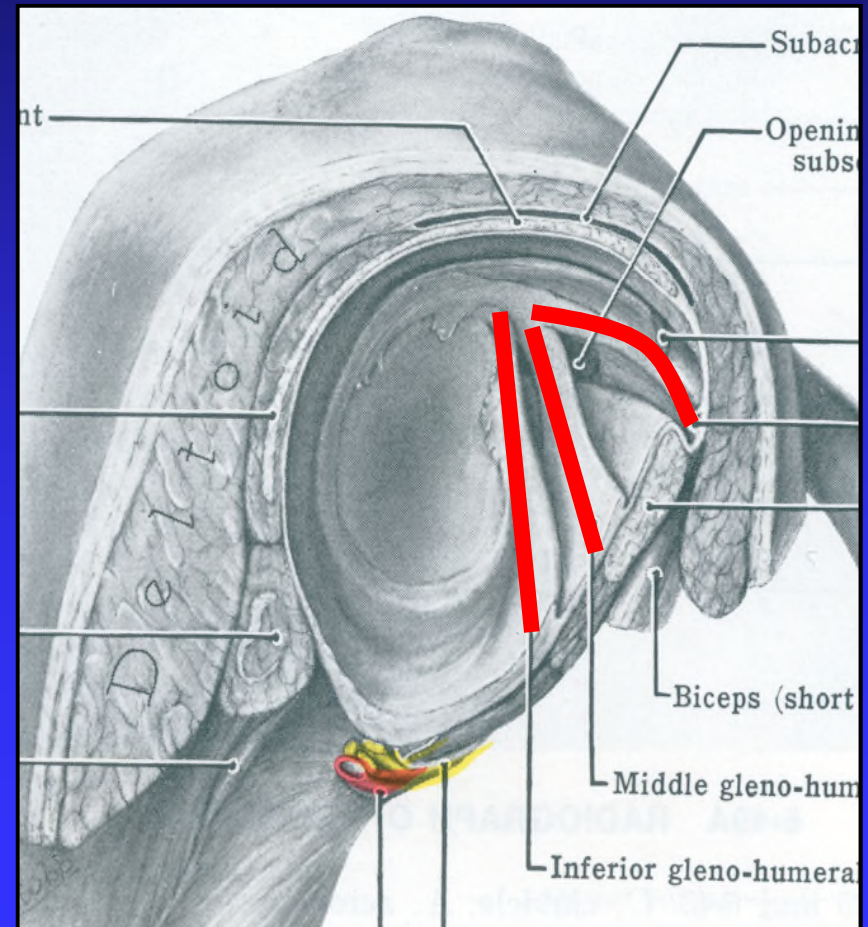

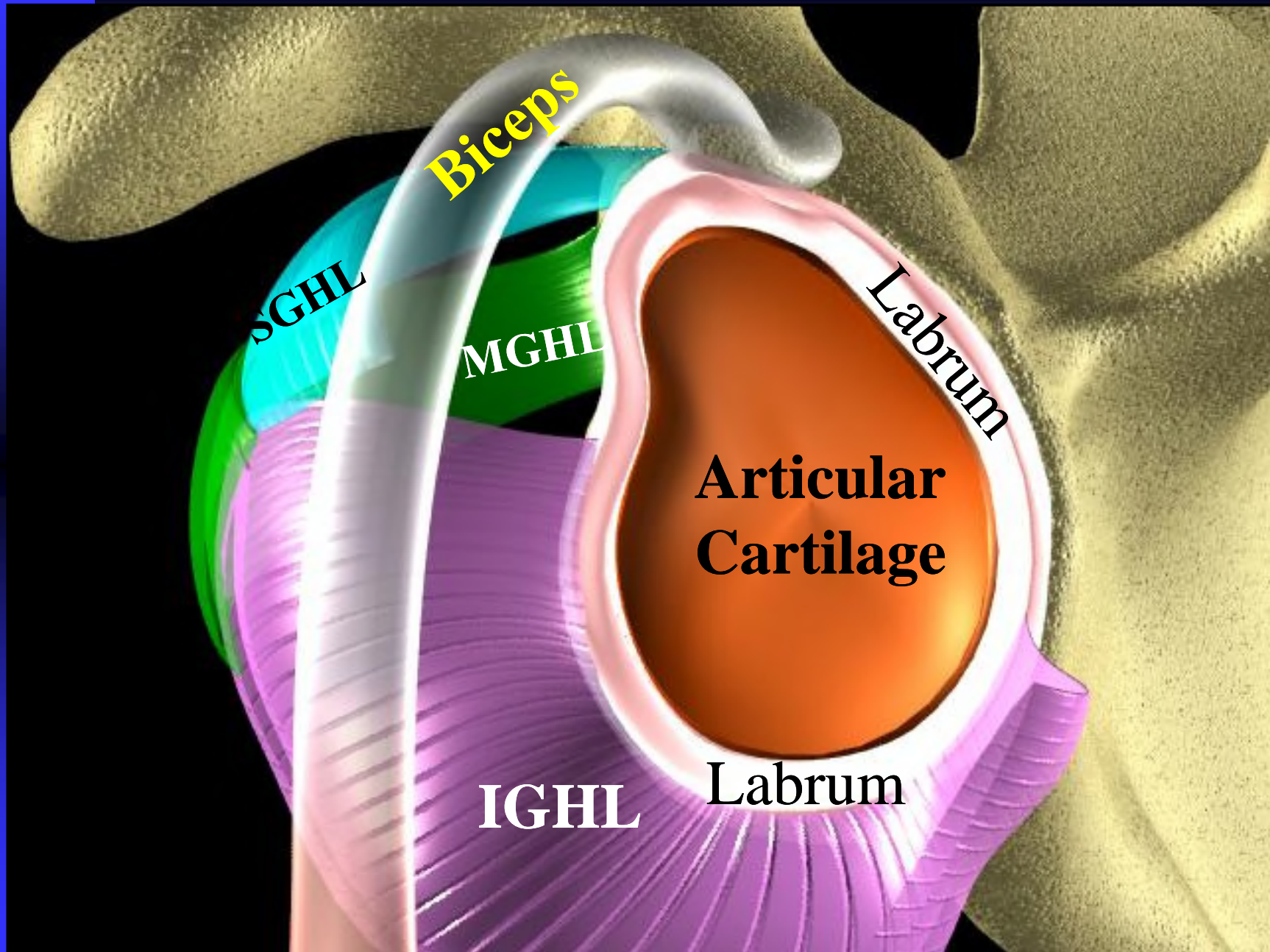

Joints and Ligaments

Glenohumeral joint

- Coracohumeral ligament
 - ◆ Coracoid to greater tub
 - ◆ Suspension of humerus
 - ◆ Inferior instability



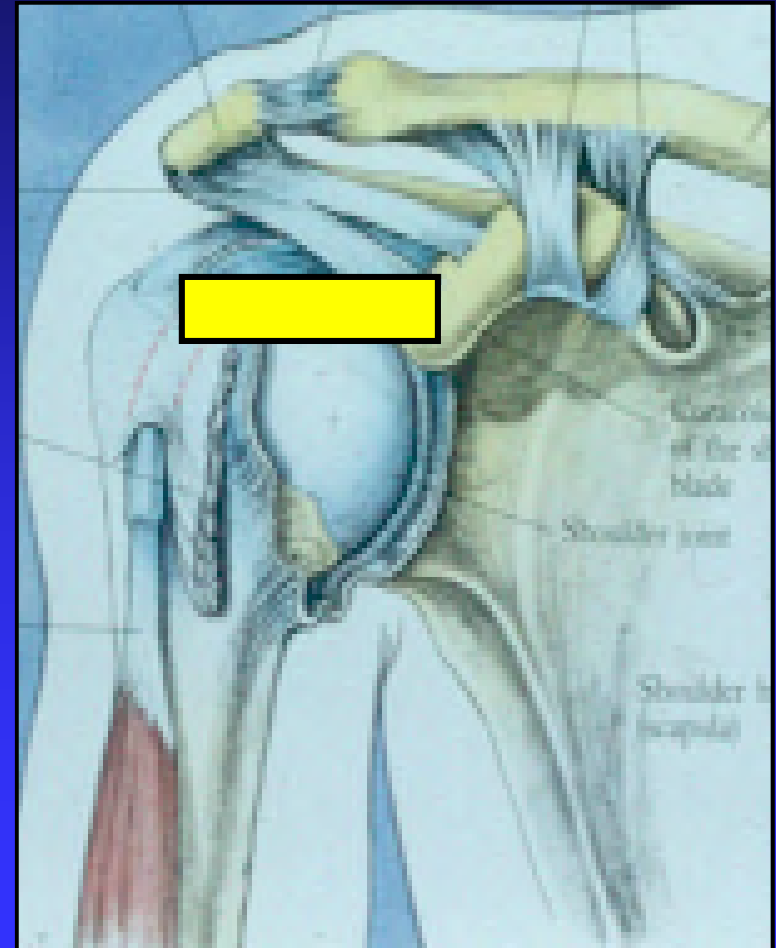

Joints and Ligaments

Glenohumeral joint

- Coracohumeral ligament
 - ◆ Coracoid to greater tub
 - ◆ Suspension of humerus
 - ◆ Inferior instability
- Coracoacromial ligament



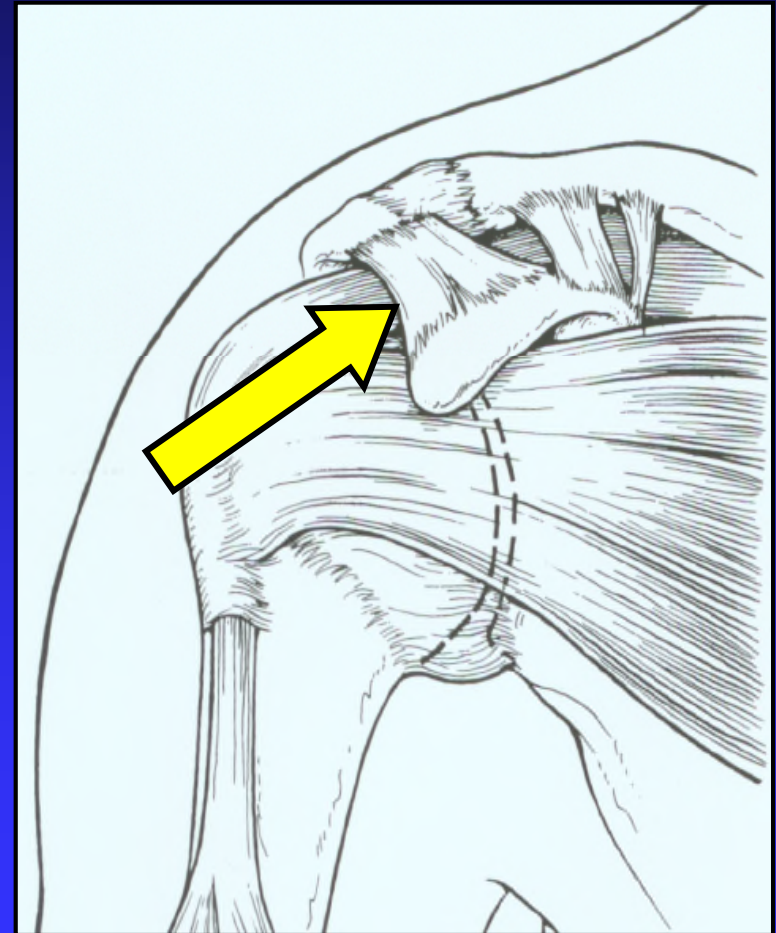

Joints and Ligaments

Glenohumeral joint

- Coracohumeral ligament
 - ◆ Coracoid to greater tub
 - ◆ Suspension of humerus
 - ◆ Inferior instability
- Coracoacromial ligament
- Transverse humeral lig
 - ◆ Connect tuberosities
 - ◆ Maintain biceps tendon



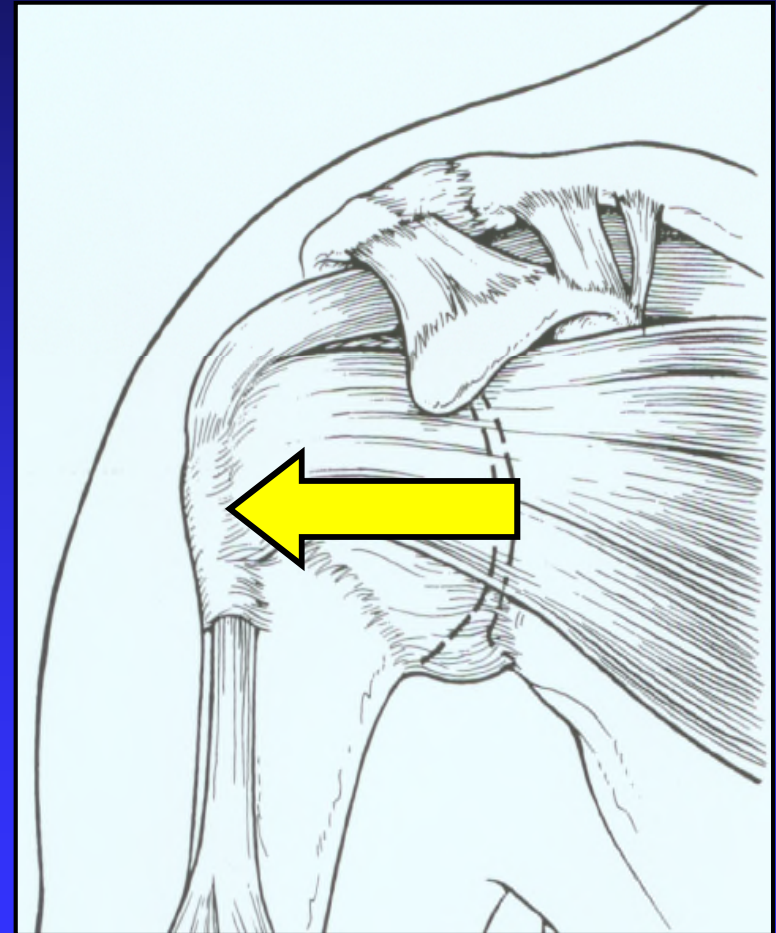

Joints and Ligaments

Scapulothoracic articulation

- Not a true joint
- Movement of scapula on chest wall
- Multiple muscles coordinate scapular movement



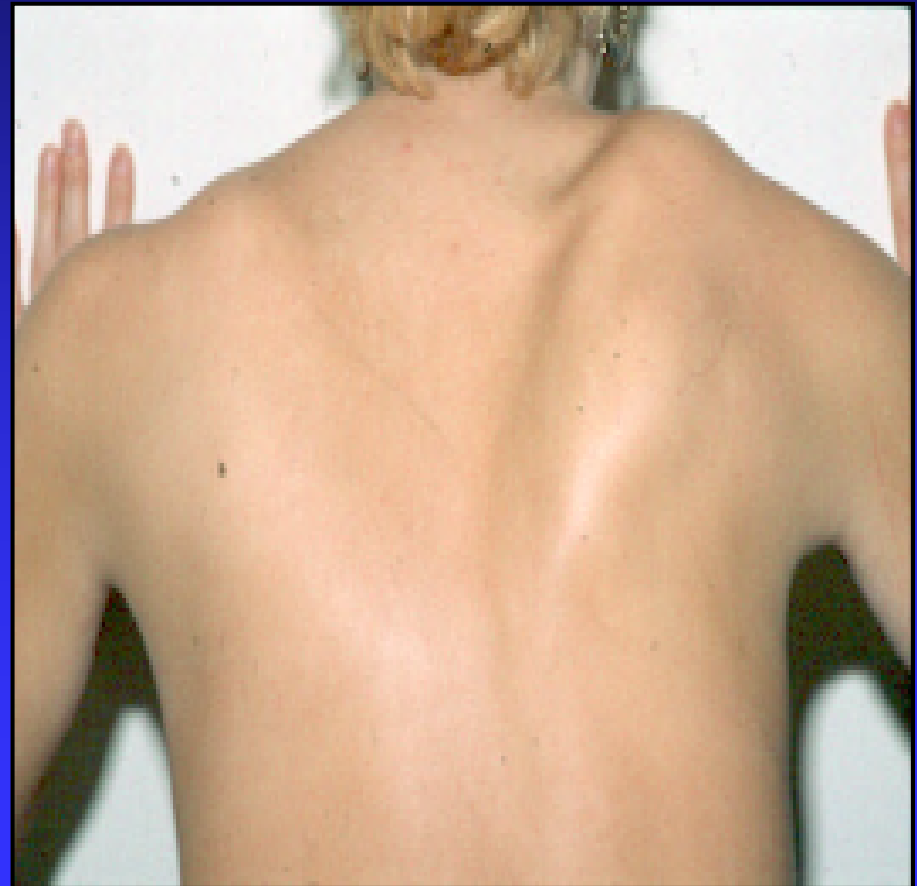

Muscles

- Rotator cuff
 - ◆ Compresses humeral head
 - ◆ Centers humerus
 - ◆ Active stabilizer
 - ◆ Resists displacing forces



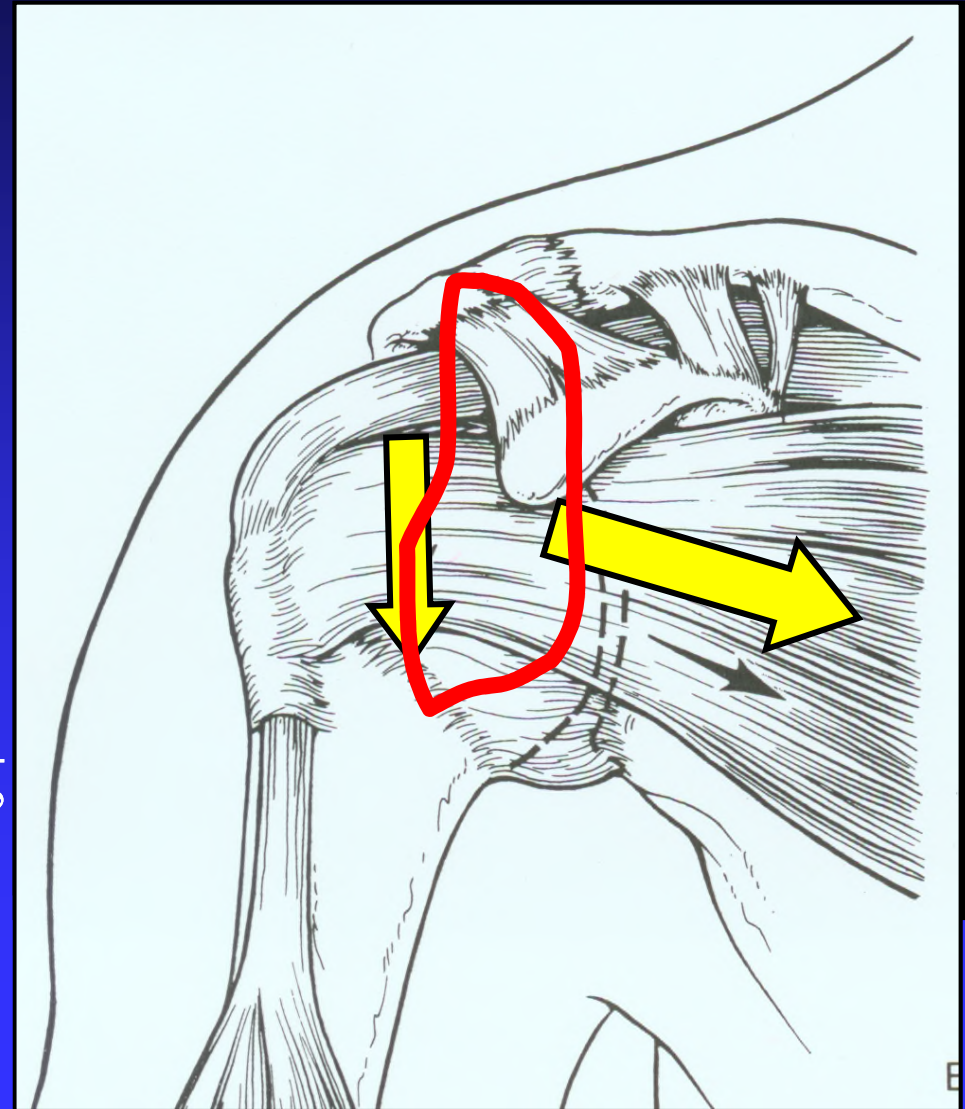

Muscles

- Supraspinatus - abduct/
depress/compress



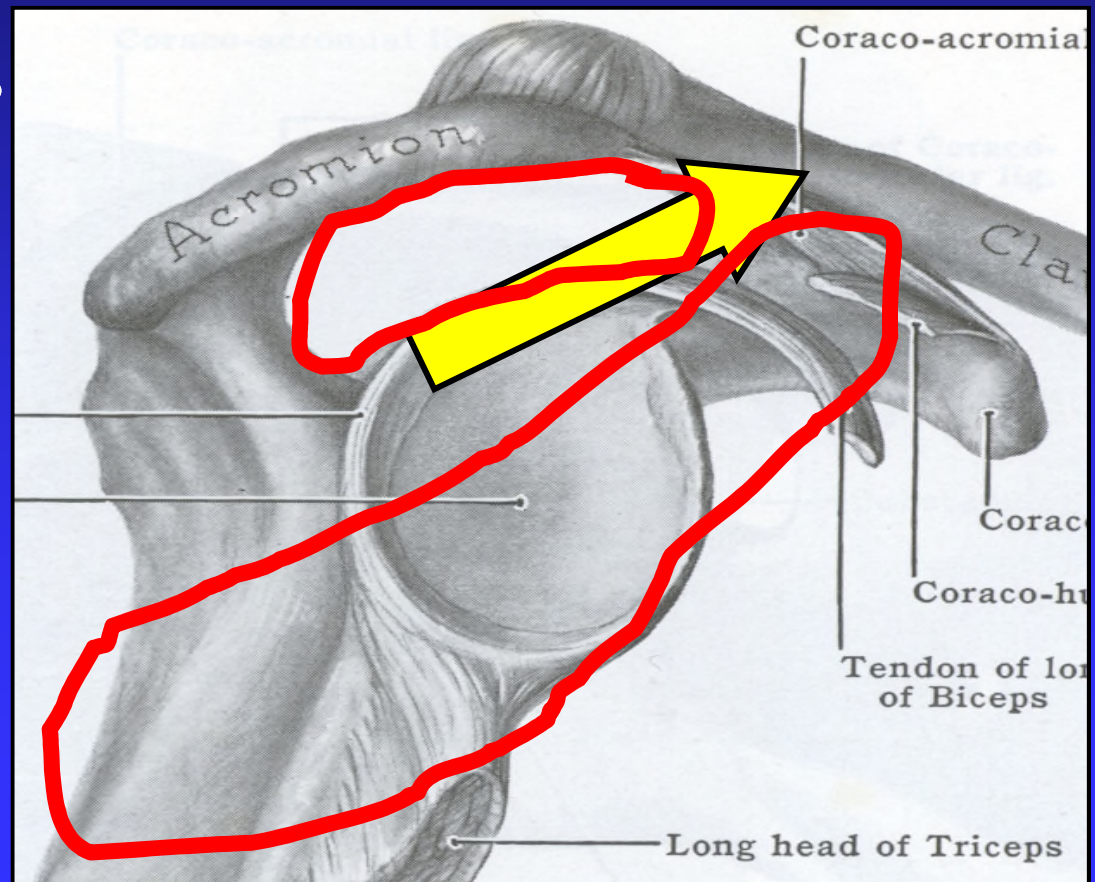

Muscles

- Supraspinatus - abduct/depress/compress
- Infraspinatus - ER/ab/ad
- Teres minor - ER/ad



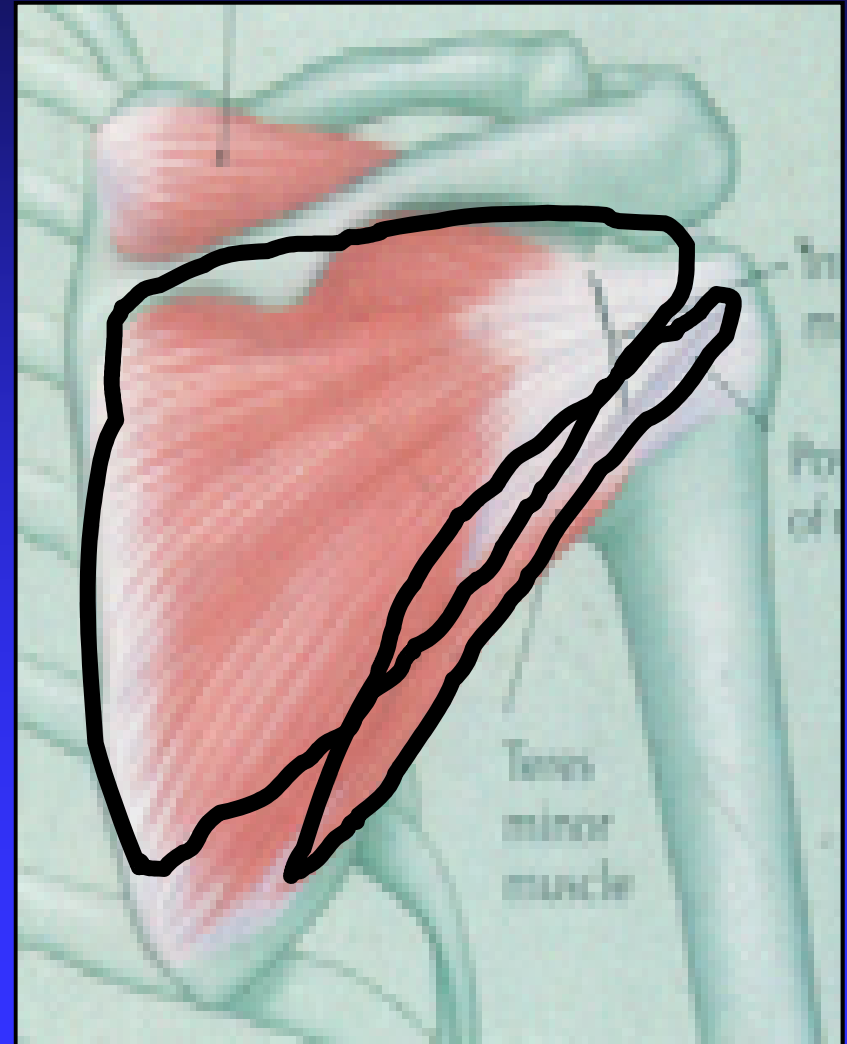

Muscles

- Supraspinatus - abduct/depress/compress
- Infraspinatus - ER/ab/ad
- Teres minor - ER/ad
- Subscapularis -IR/ab/ad/flex/extend



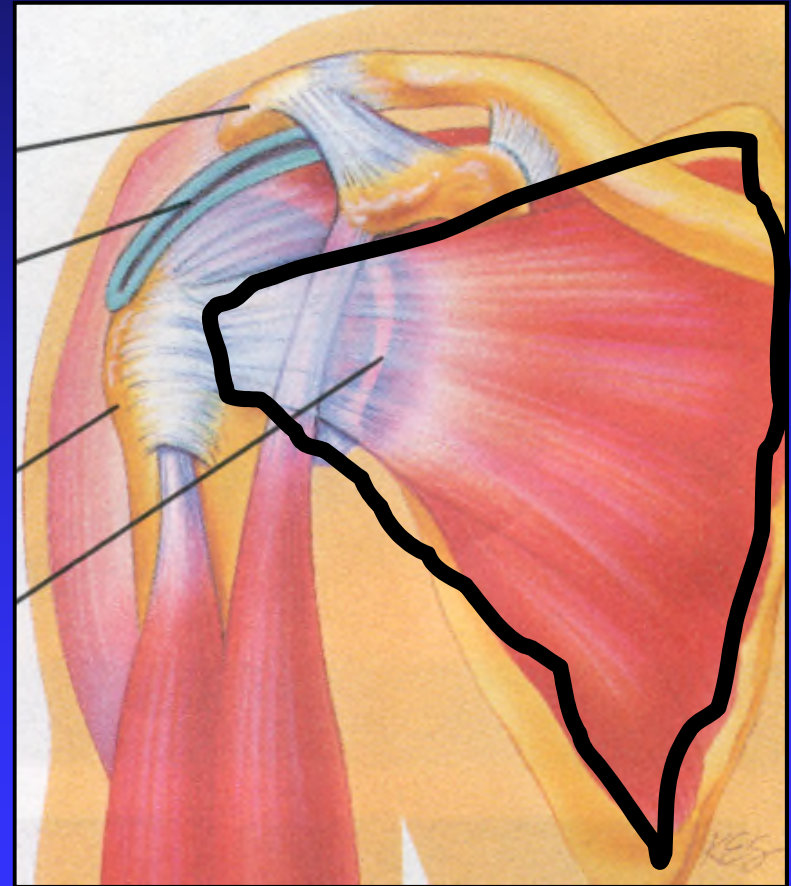

Muscles

- Biceps - flex, supinate, depress humerus
- Coracobrachialis-flex/ad
- Pec major - flex/ad/IR
- Pec minor - draw scapula forward and downward



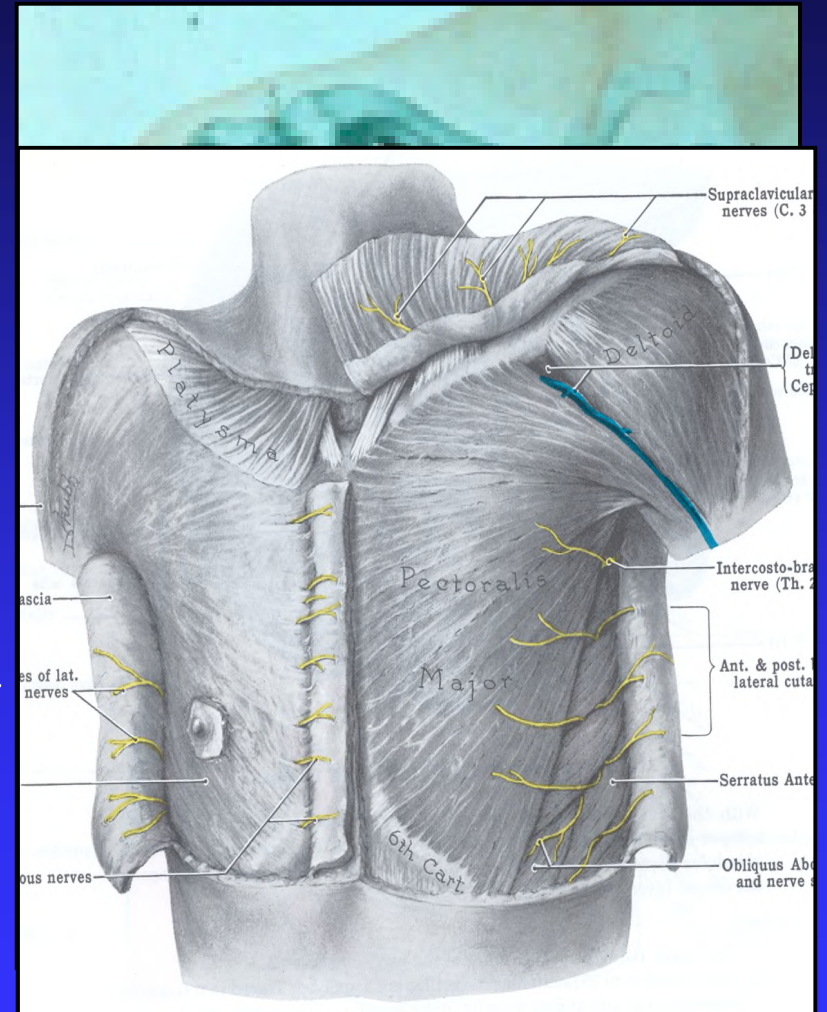

Muscles

- Subclavius - hold shoulder down and forward
- Deltoid - primary mover
- Triceps - ex/ad
- Teres major - ad/ex/IR
- Serratus - stabilize, rotate, draw scapula forward



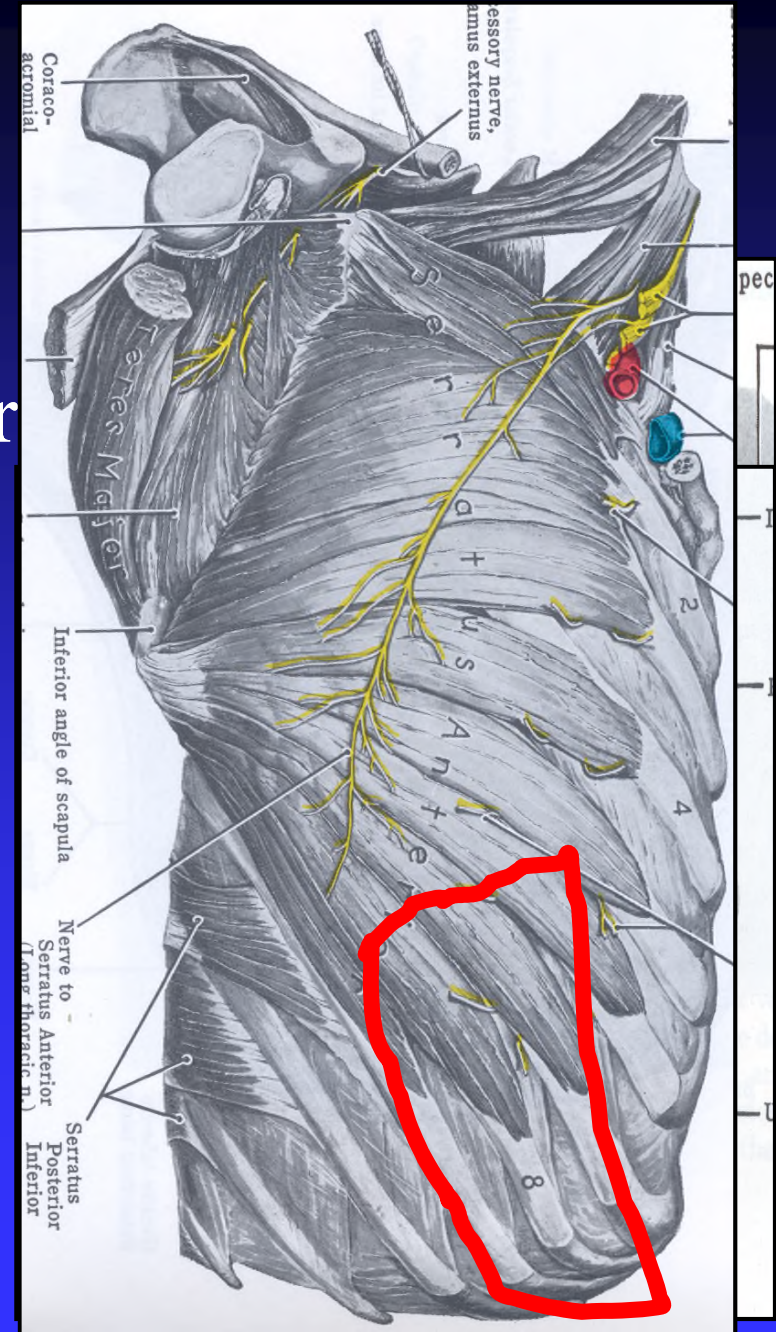

Muscles

- Rhomboids - draw scapula medial, depress shoulder
- Levator scapula - elevate and rotate scapula
- Lattisimus dorsi - ex/ad/IR
- Trapezius – raises, lowers, rotates, adducts scapula



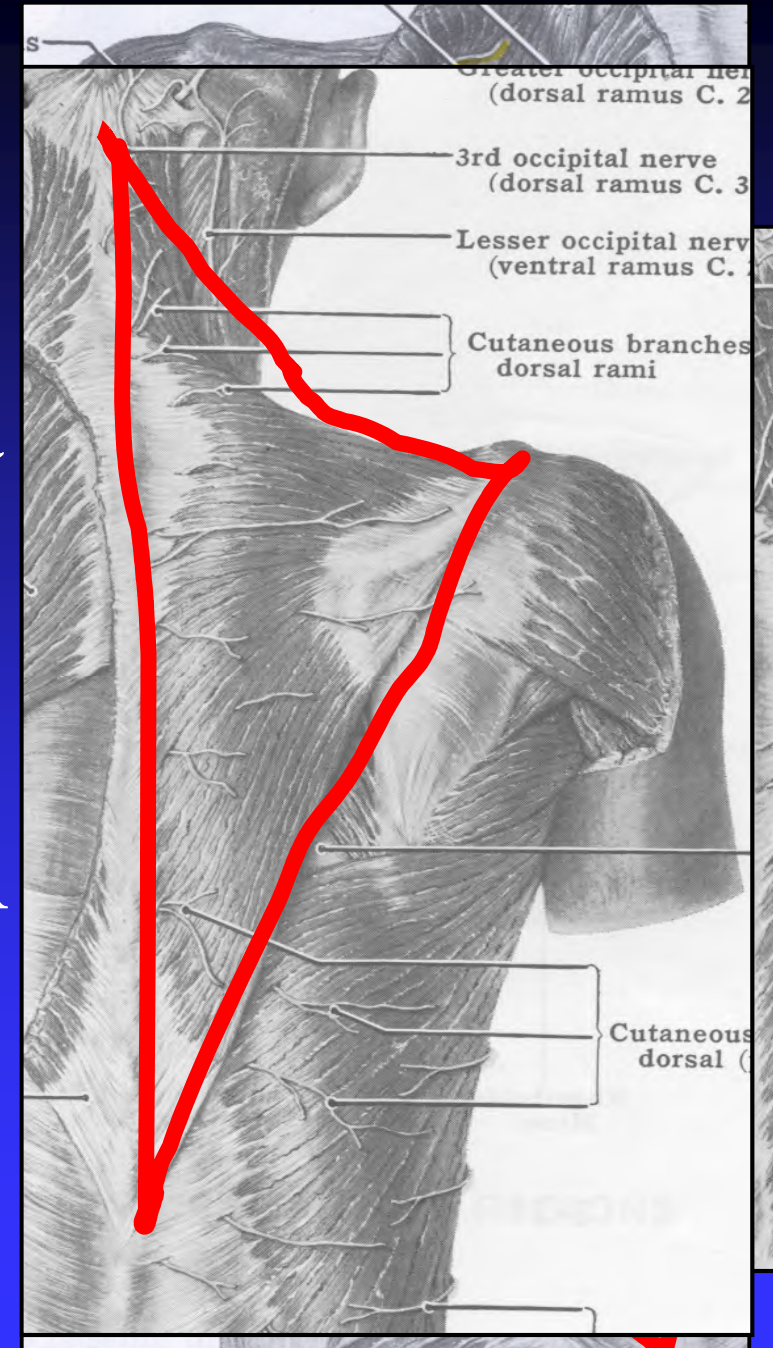

Neurovascular

- Brachial Plexus

- ◆ Roots
- ◆ Trunks
- ◆ Divisions
- ◆ Cords
- ◆ Nerves

- Axillary Artery

- Subclavian Vein



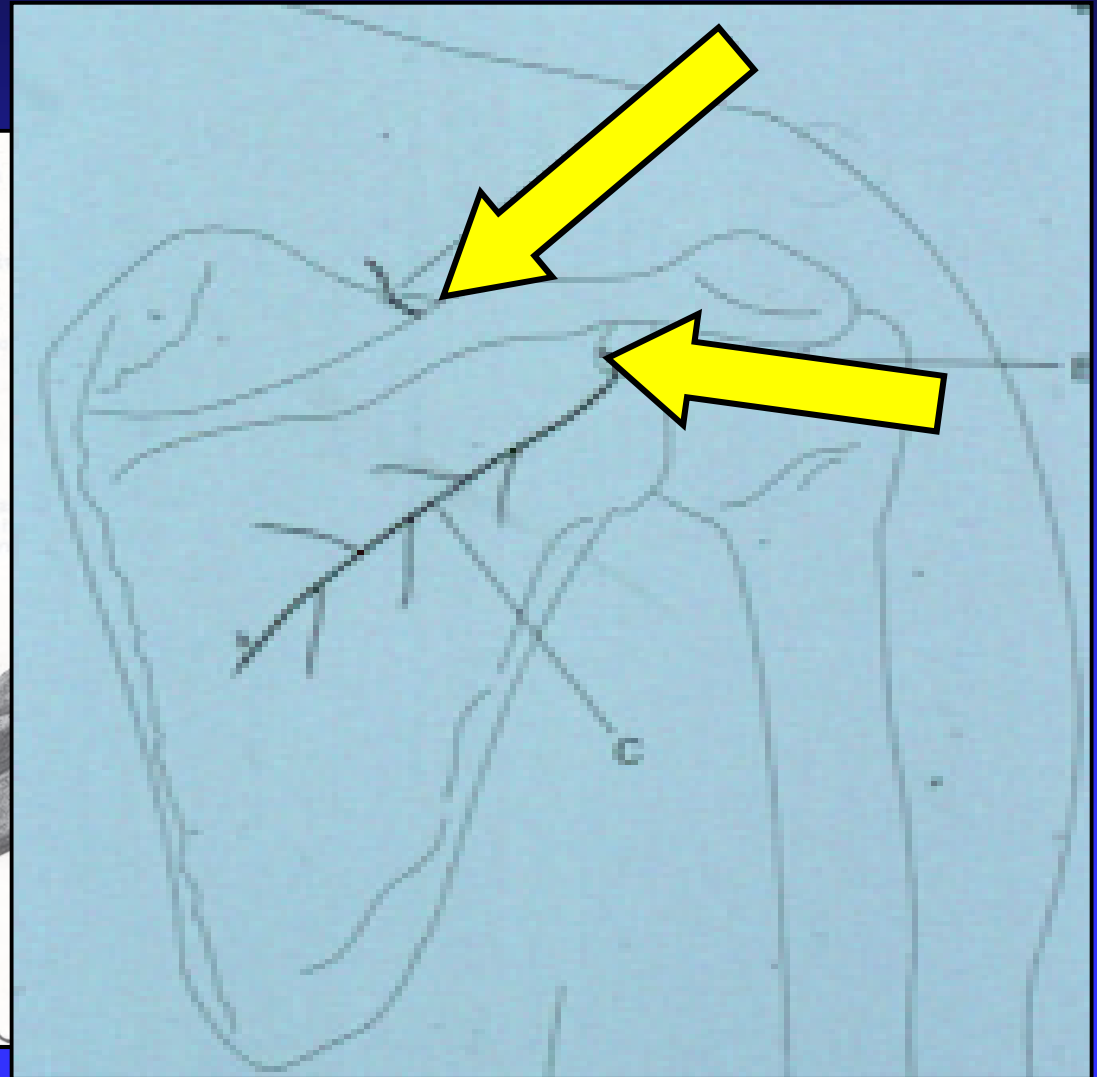

Neurovascular

■ Brachial Plexus

- ◆ Roots
- ◆ Trunks
- ◆ Divisions
- ◆ Cords
- ◆ Nerves

■ Axillary Artery

■ Subclavian Vein



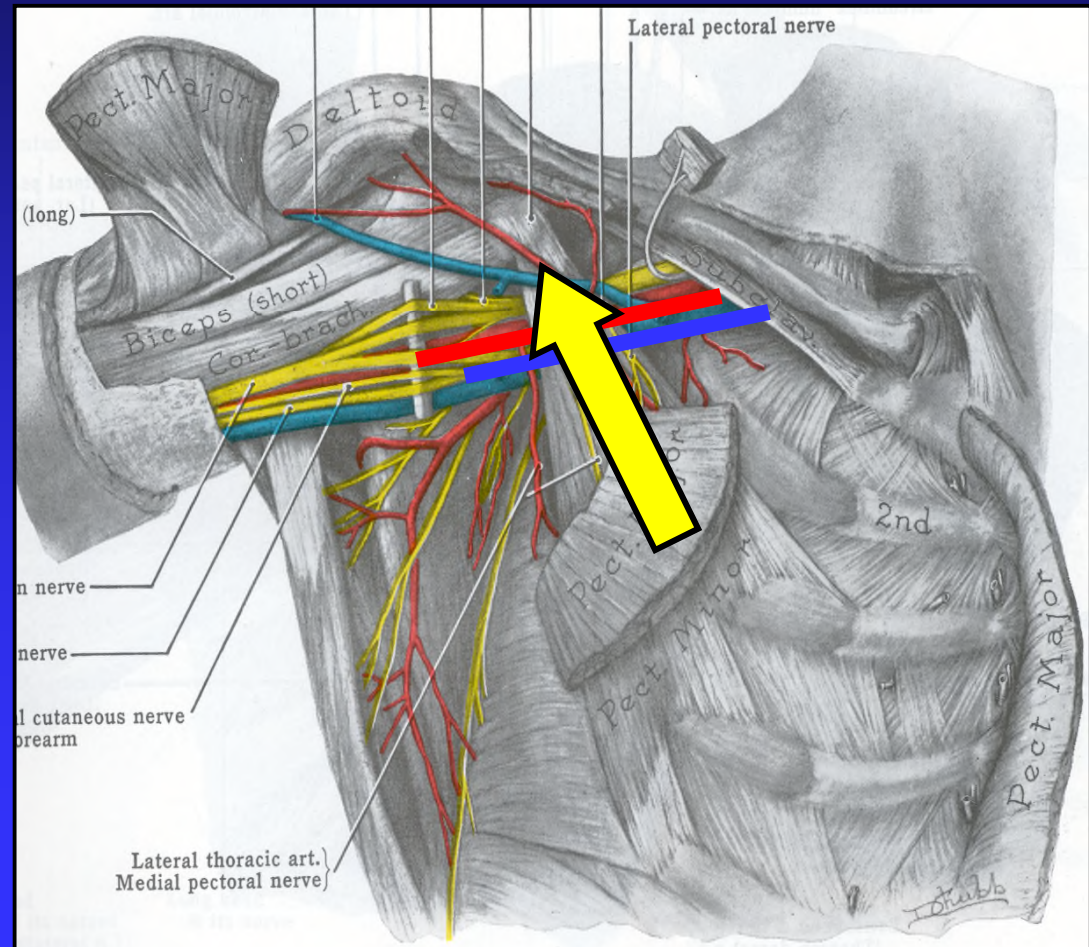

Bursae

■ Bursae

- ◆ Subacromial
- ◆ Subdeltoid
- ◆ Subscapular
- ◆ Biceps
- ◆ Scapulothoracic



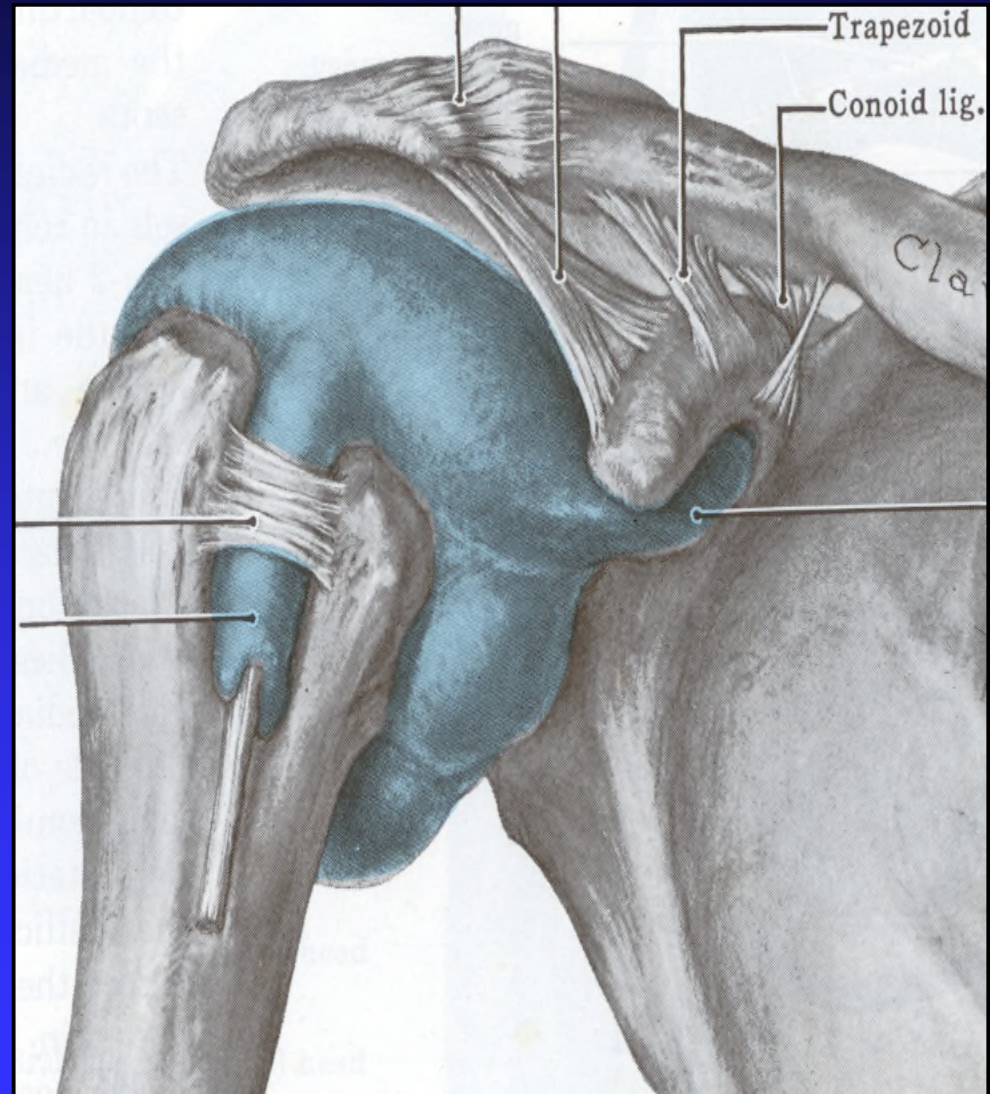

Shoulder Injuries in the Industrial Athlete

- Anatomy
- Biomechanics
- History
- Examination
- Common Injuries

Shoulder Biomechanics

- Result of 4 joints moving simultaneously and synchronously
- Humerus moves 2x as fast and far as scapula
- Abduction 180° -- Adduction 45°
- Flexion 160° -- Extension 45°
- Internal Rotation 90° -- External Rotation 100°
- Scapula -- elevate/depress, pro/retract

Shoulder Biomechanics

- Sternoclavicular joint
 - ◆ 35° anterior/posterior
 - ◆ 35° elevation
 - ◆ 45° rotation



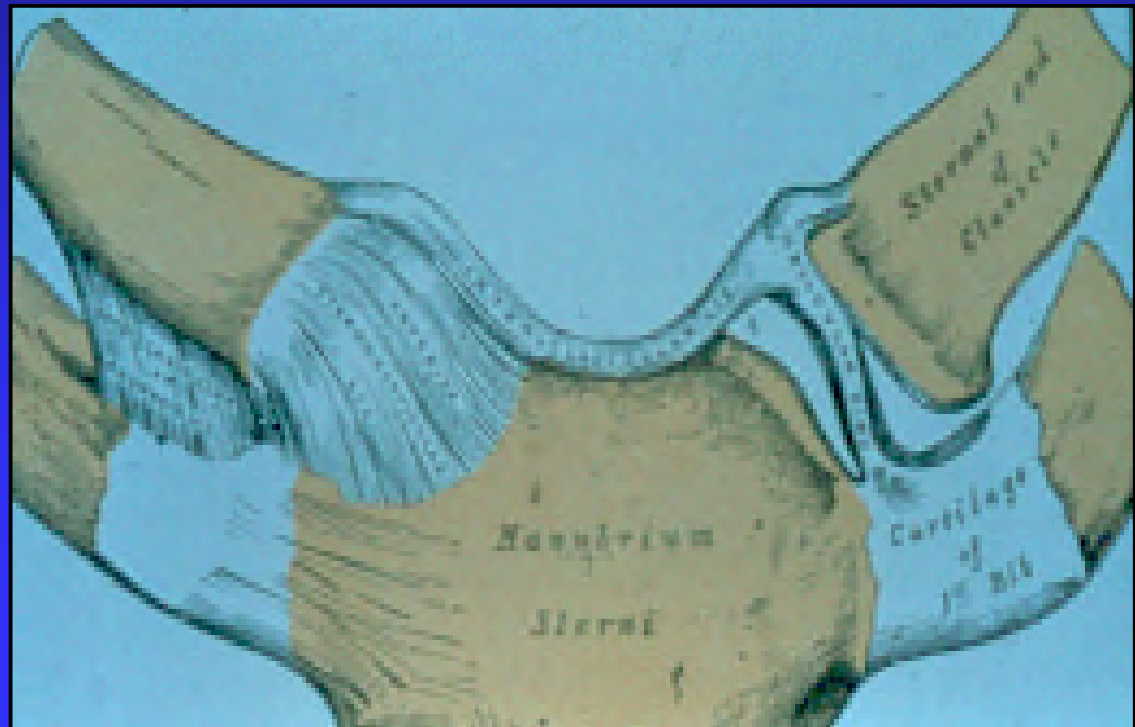

Shoulder Biomechanics

- Sternoclavicular joint
 - ◆ 35° anterior/posterior
 - ◆ 35° elevation
 - ◆ 45° rotation
- Acromioclavicular joint
 - ◆ 20° rotation first 20°
 - ◆ 20° rotation last 40°



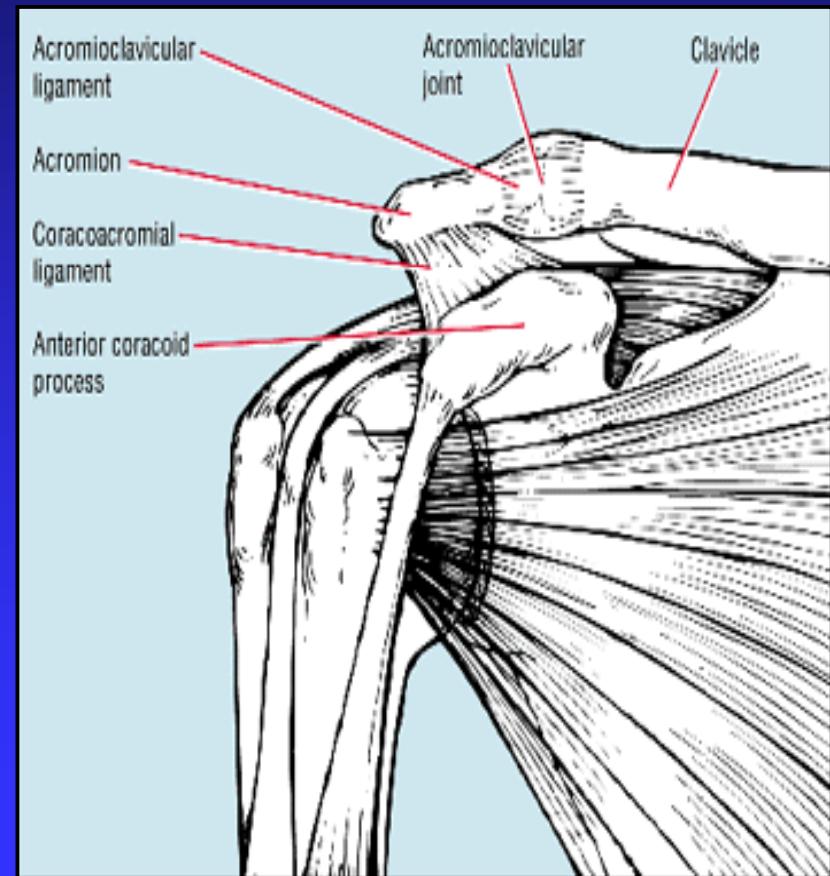

Shoulder Biomechanics

- Scapulothoracic joint
 - ◆ none during first 60° flexion or 30° abduction
 - ◆ synchronous with GH
 - ◆ 3° GH for each 2° ST



Shoulder Biomechanics

- Glenohumeral joint
 - ◆ 2/3 ab/flex, most ad/ext, all rotation
 - ◆ gliding and rolling
 - ◆ 3mm upward shift
 - ◆ instant center of rotation
 - ◆ effect of SC and AC joint and scapula motion
 - ◆ stability



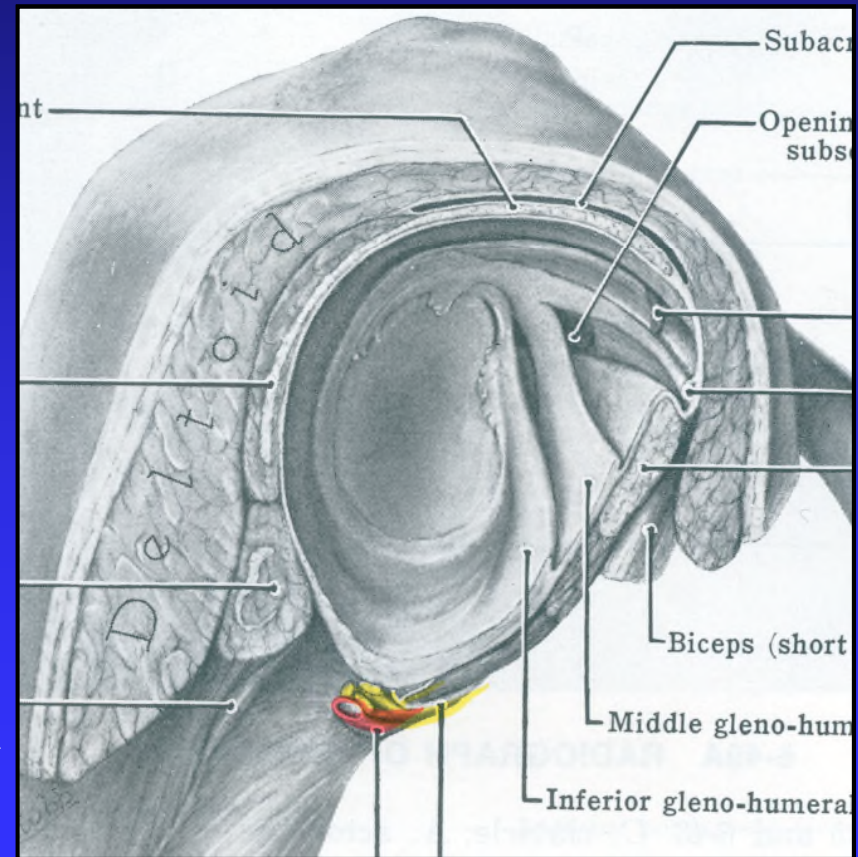

Shoulder Biomechanics

glenohumeral stability-static

- Bone
- Labrum
- GH Ligaments
- Concavity-compression
- Capsule
- Finite joint volume



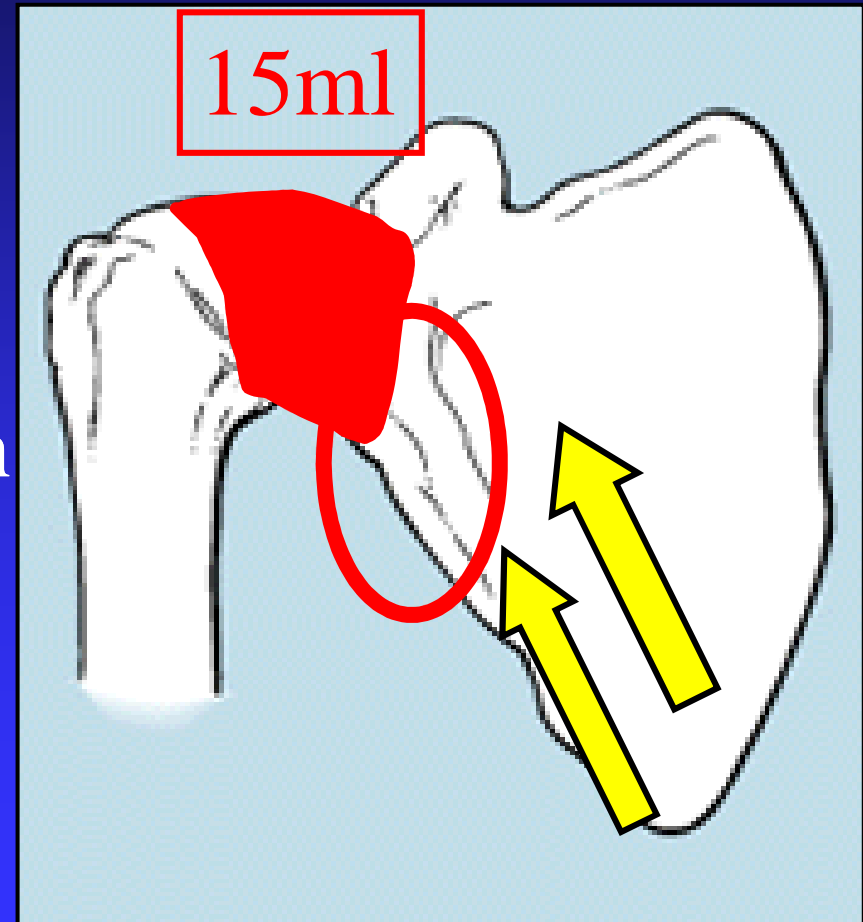

Shoulder Biomechanics

glenohumeral stability-dynamic

- Passive muscle bulk
- Muscle contraction
 - ◆ compresses joint surface
 - ◆ stiffens capsule
 - ◆ physical barrier
 - ◆ restraint
 - ◆ redirects joint reactive force to center of glenoid



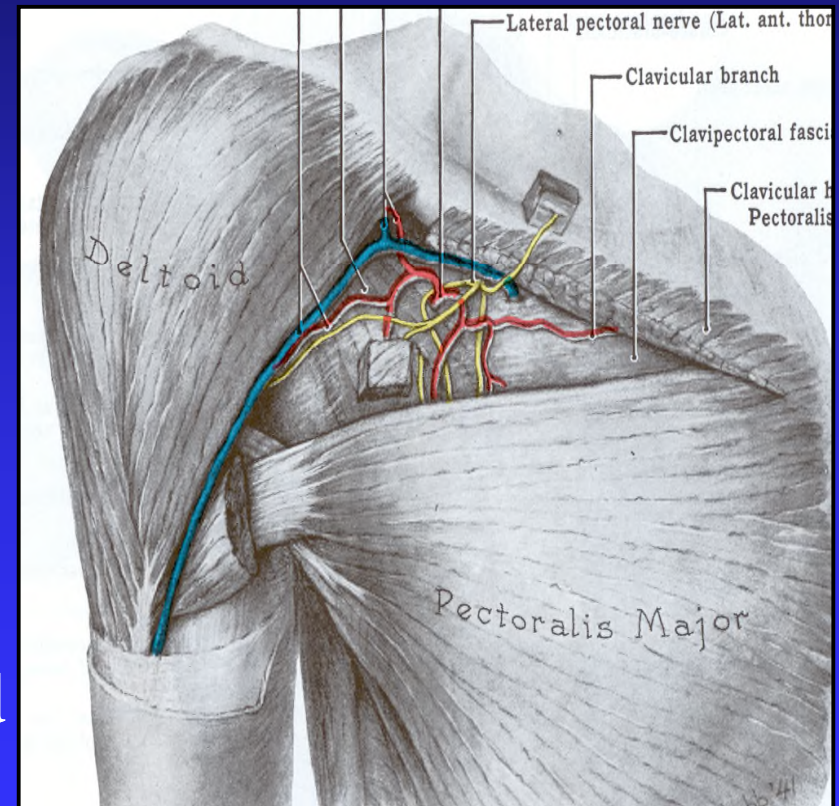

Shoulder Injuries in the Industrial Athlete

- Anatomy
- Biomechanics
- History
- Examination
- Common Injuries



History

- History and exam essential for accurate DX
- Accurate diagnosis is required for successful treatment of any shoulder disorder
- Mechanism of injury is most important factor

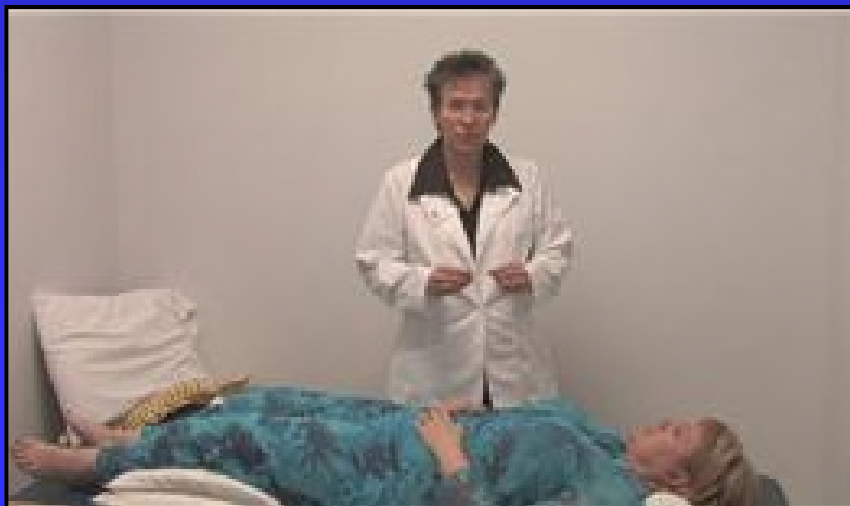

History

- Chief complaint
 - ◆ Pain
 - ◆ Instability
 - ◆ Weakness
 - ◆ Loss of motion
 - ◆ Functional disability
 - ◆ Deformity
 - ◆ Catching/crepitus



History



- Symptom onset-acute or chronic
- Qualitate and quantitate symptoms
- Activities that aggravate/relieve symptoms
- Night, exertional, radiating pain
- Paresthesias, dead arm, weakness
- Looseness, slipping sensation, shoulder “popping out of joint”

History

- Muscle atrophy or fatigue
- Clicking, catching, grinding, grating
- Edema
- Coolness, cyanosis
- Trauma
- Overuse risk factors



History

- Age, occupation, avocation, and handedness
- Job demands
- General medical health
- Medication
- Connective tissue diseases
- Workers compensation
- Litigation



Shoulder Injuries in the Industrial Athlete

- Anatomy
- Biomechanics
- History
- Examination
- Common Injuries



Examination

- Inspection-atrophy, swelling, discoloration
- ROM-symmetric, compensatory changes
- Palpation-deformity, tenderness
- Strength
- Impingement and stability
- Neck exam
- Neurovascular exam-sensation and reflexes

Examination *range of motion*



Examination

palpation



Examination

strength and impingement testing



Examination

stability sitting



Examination

stability supine



Examination *radiographs*

- AP, true AP
- Westpoint
- Axillary
- Outlet view
- Y view



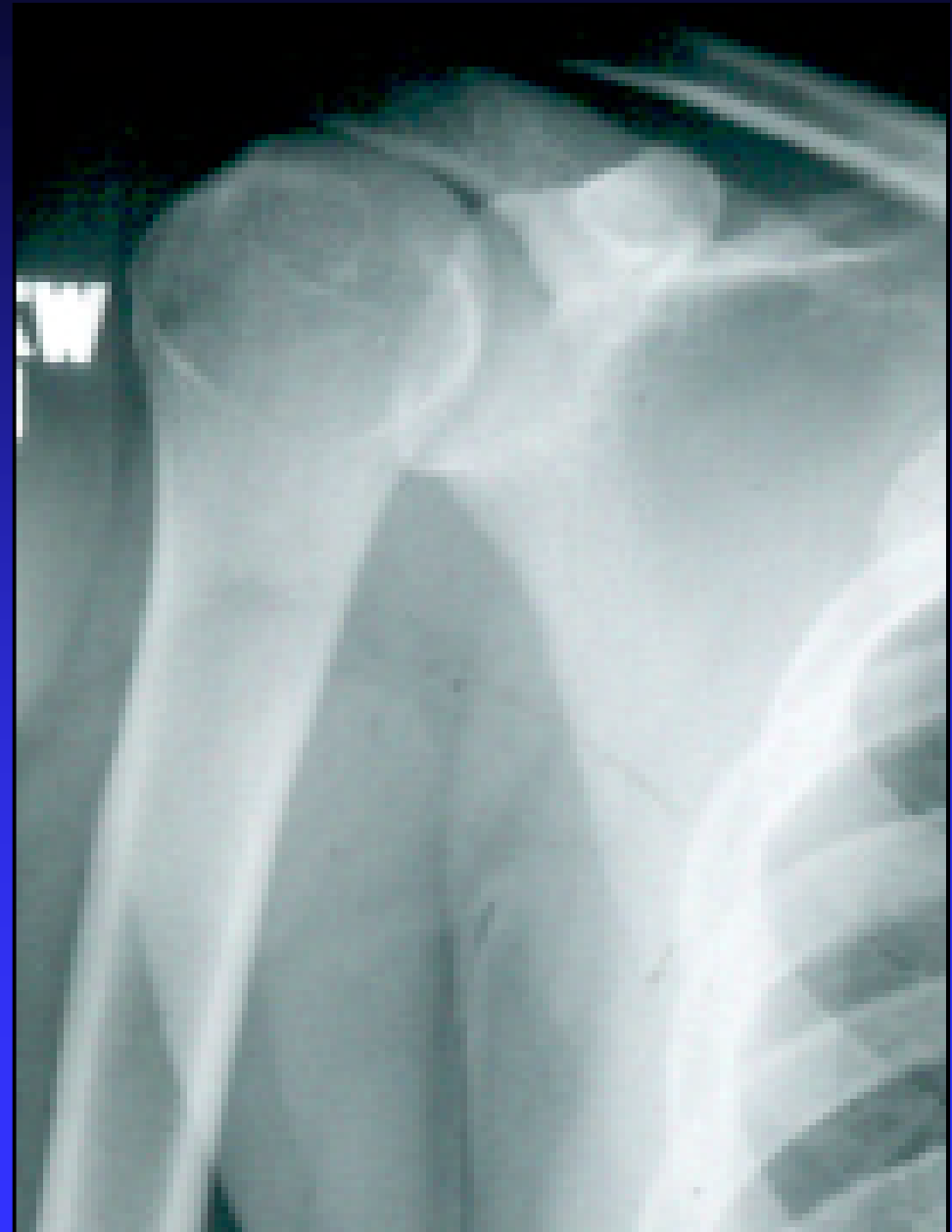

Examination *radiographs*

- AP, true AP
- Westpoint
- Axillary
- Outlet view
- Y view



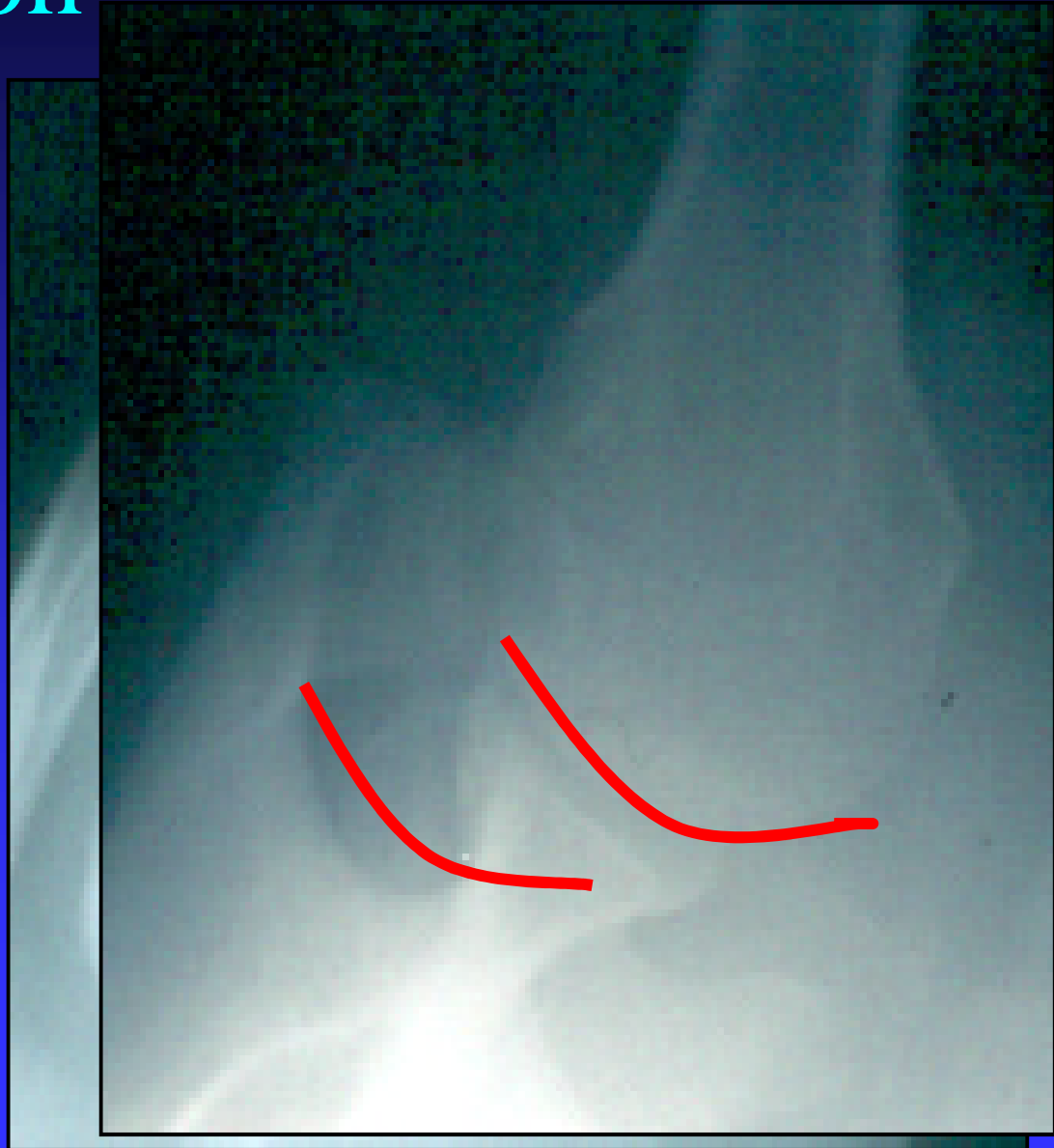

Examination *radiographs*

- AP, true AP
- Westpoint
- Axillary
- Outlet view
- Y view



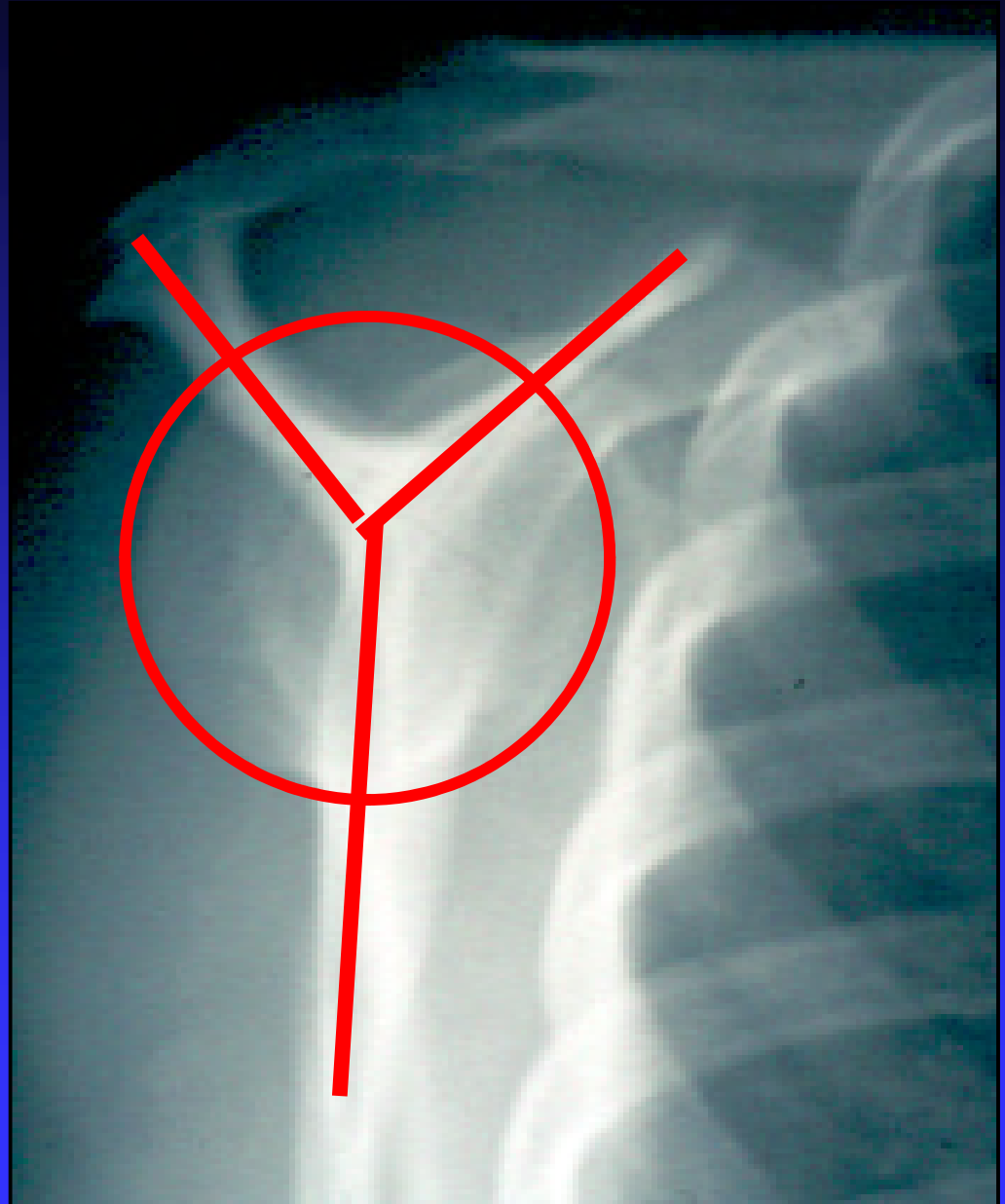

Examination *radiographs*

- AC/SC joints
- Scapula



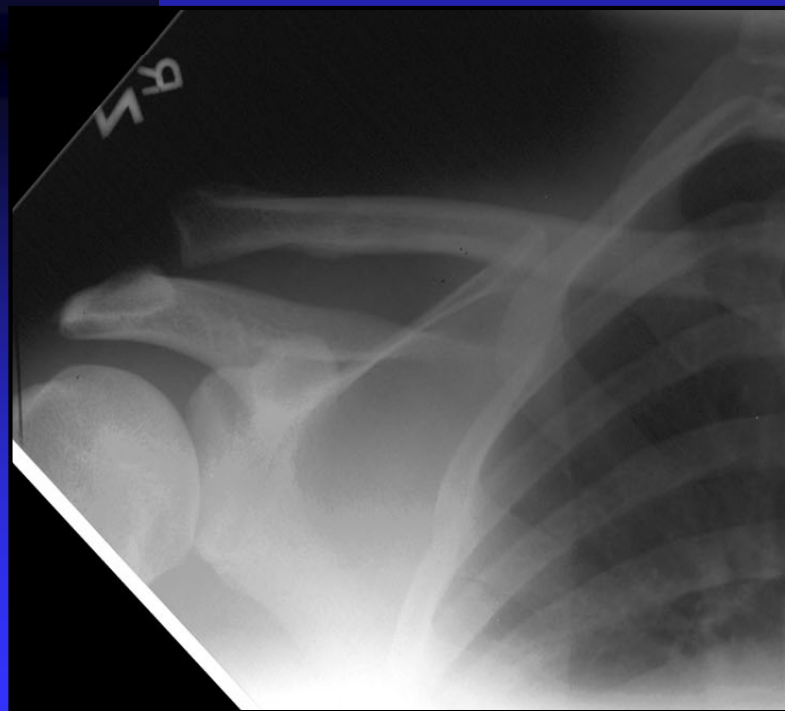

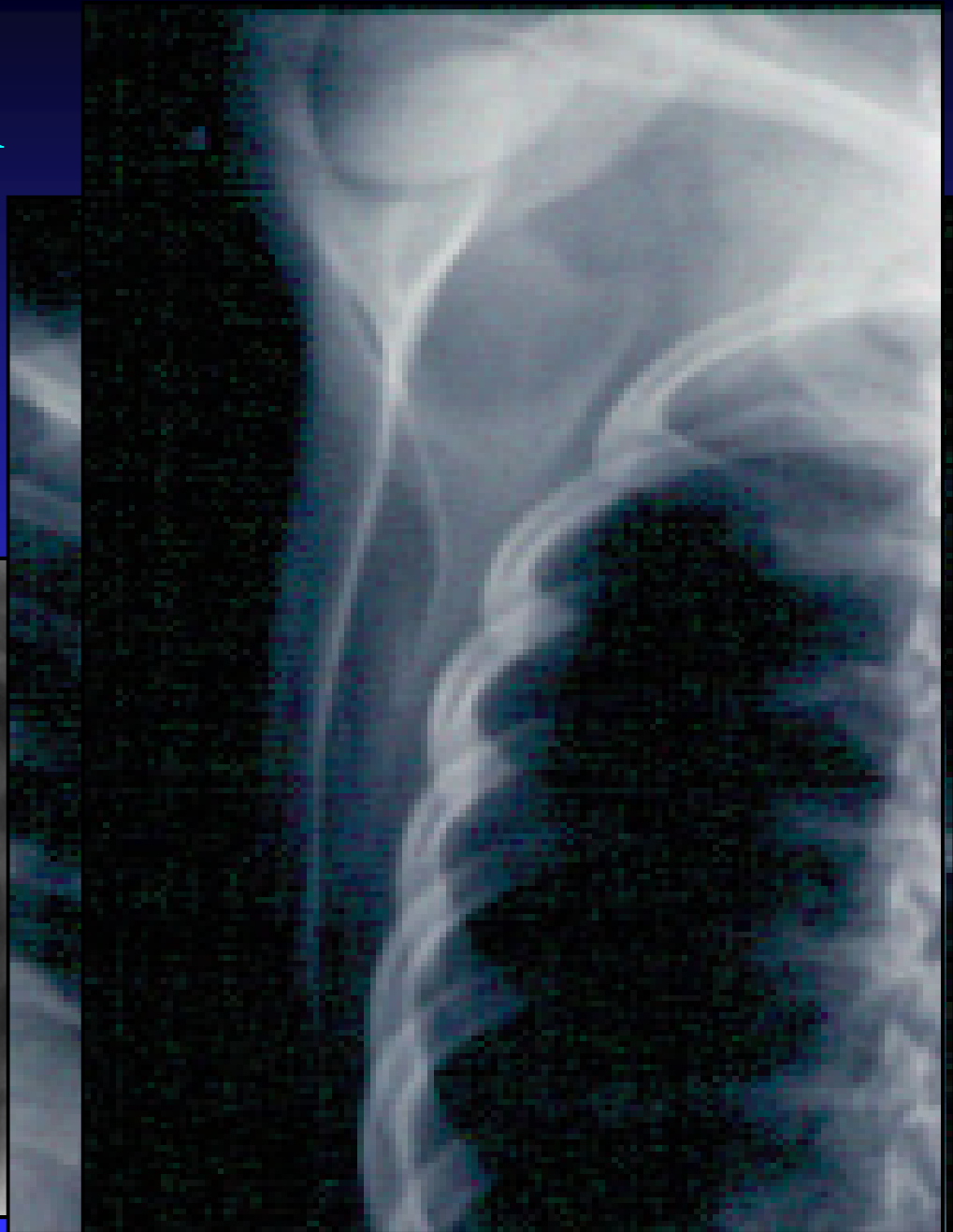

Shoulder Injuries in the Industrial Athlete

- Anatomy
- Biomechanics
- History
- Examination
- Common Injuries



Common Shoulder Disorders

- SC dislocation
- Clavicle fracture
- AC sprain
- AC osteolysis
- Impingement
- Instability
- Subluxation and dislocation
- Labral tear
- Bicipital tendinitis
- Adhesive capsulitis
- Referred pain

Common Shoulder Disorders

- SC dislocation
- Clavicle fracture
- AC sprain
- AC osteolysis
- Impingement
- Instability
- Subluxation and dislocation
- Labral tear
- Bicipital tendinitis
- Adhesive capsulitis
- Referred pain

Sternoclavicular dislocation

- Only articulation between arm and axial skeleton
- 95% anterior
- Anterior = indirect force to PL or AL shoulder
- Posterior = direct blow to medial clavicle



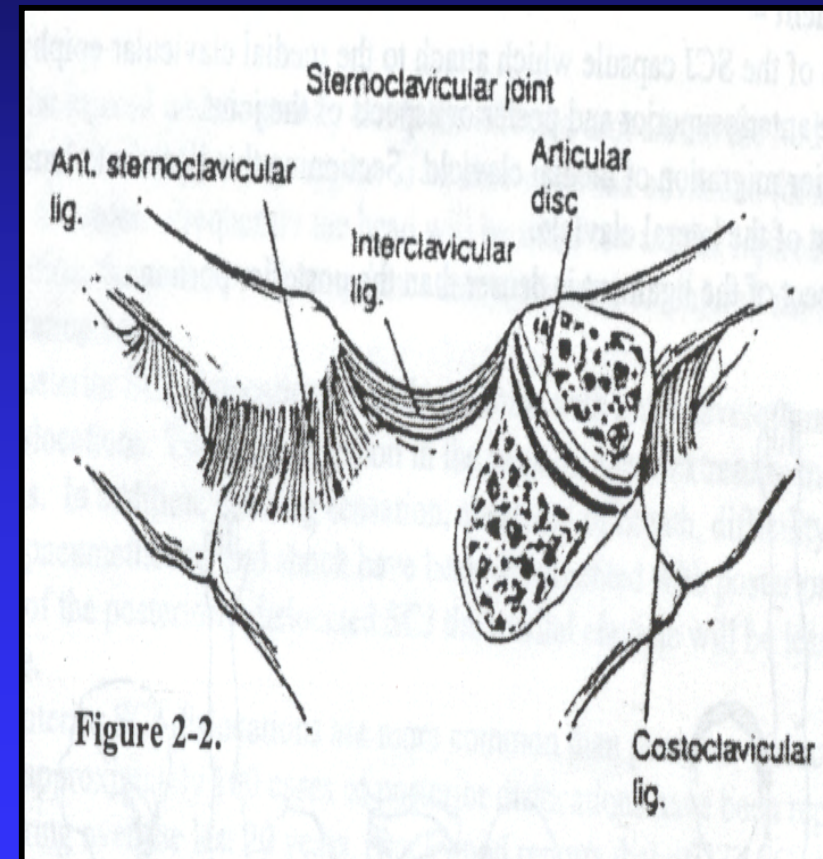

Sternoclavicular dislocation

- Only articulation between arm and axial skeleton
- 95% anterior
- Anterior = indirect force to PL or AL shoulder
- Posterior = direct blow to medial clavicle



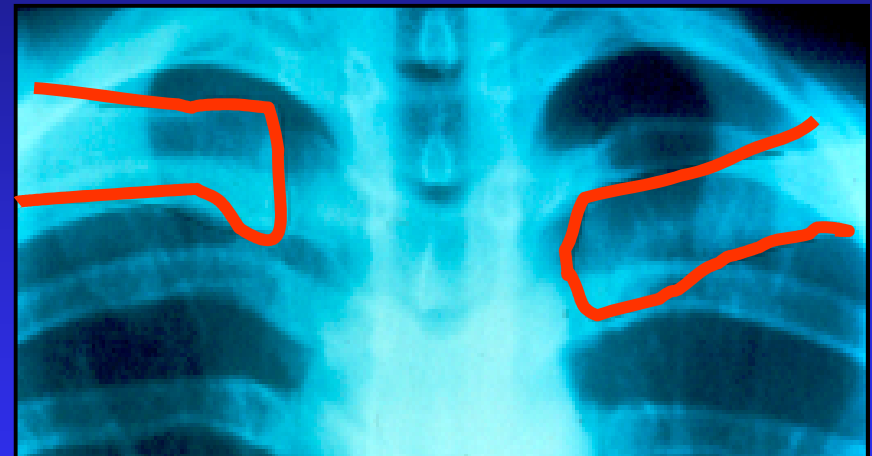

Sternoclavicular dislocation

■ Reduction

- ◆ Anterior = Axial traction, downward pressure on clavicle
- ◆ Posterior = Axial traction, upward pull

■ Figure of 8, sling, ice, analgesics

■ Injection



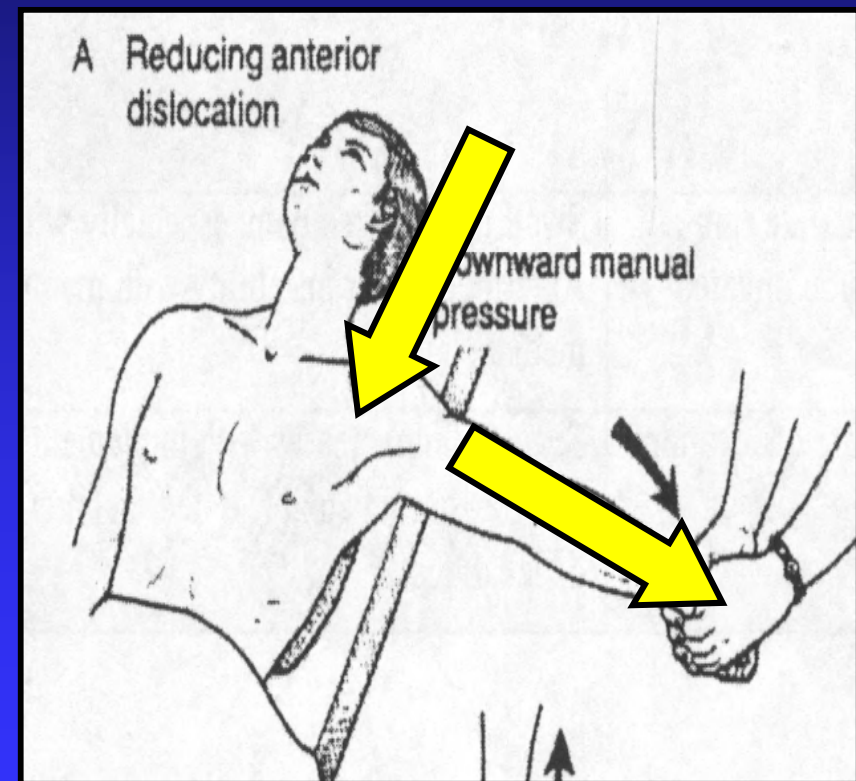

Sternoclavicular dislocation

■ Reduction

- ◆ Anterior = Axial traction, downward pressure on clavicle
- ◆ Posterior = Axial traction, upward pull

■ Figure of 8, sling, ice, analgesics

■ Injection

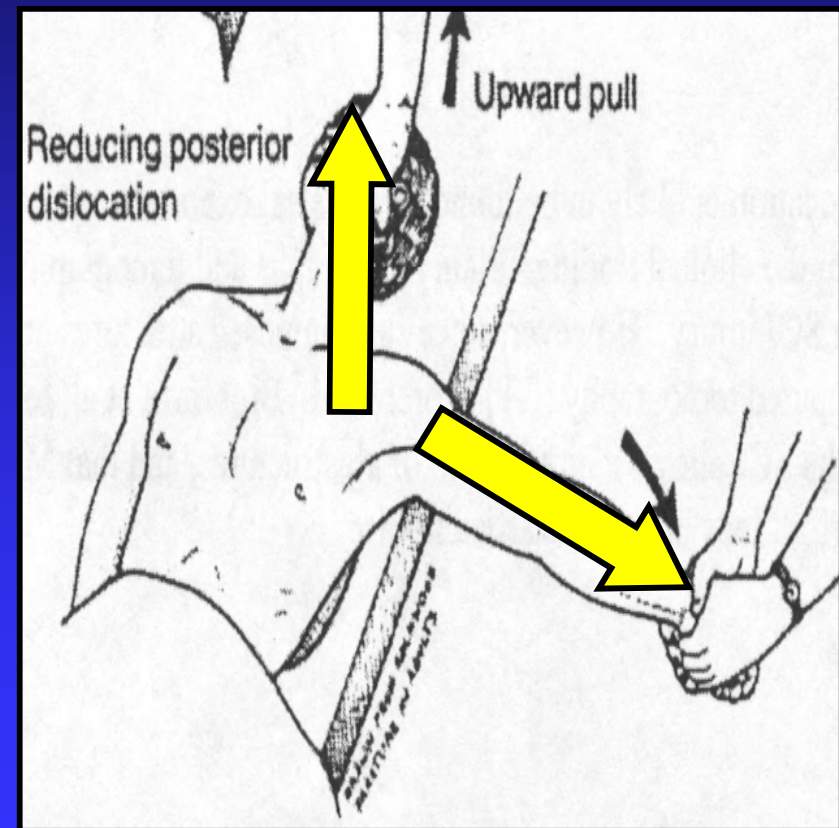

Common Shoulder Disorders

- SC dislocation
- Clavicle fracture
- AC sprain
- AC osteolysis
- Impingement
- Instability
- Subluxation and dislocation
- Labral tear
- Bicipital tendinitis
- Adhesive capsulitis
- Referred pain

Clavicle fracture

- Multiple classification systems
- 80% middle, 5% medial, 15% distal
- Fall on shoulder or outstretched arm, direct trauma
- Medial physis fuses at age 22-25



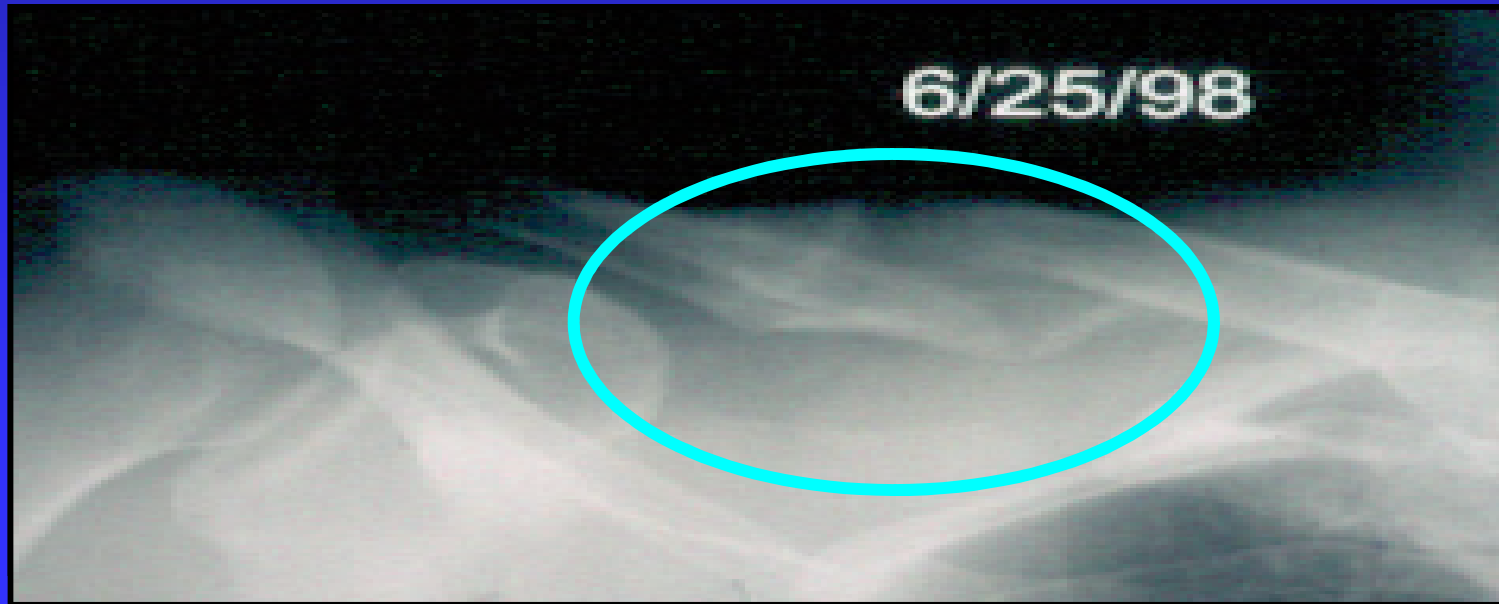

Clavicle fracture

- Figure of 8, shoulder immobilizer, exogen
- Displaced or distal may require operative fixation
- Rehab after period of immobilization
- Return to full activity in 4-12 weeks



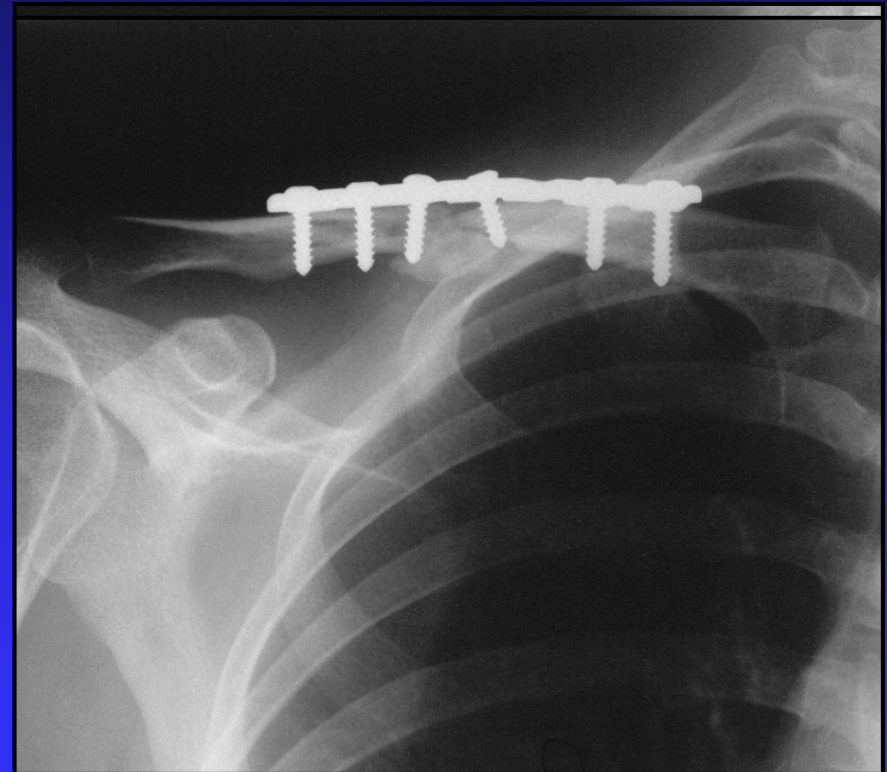

Clavicle fracture

- Figure of 8, shoulder immobilizer, exogen
- Displaced or distal may require operative fixation
- Rehab after period of immobilization
- Return to full activity in 4-12 weeks

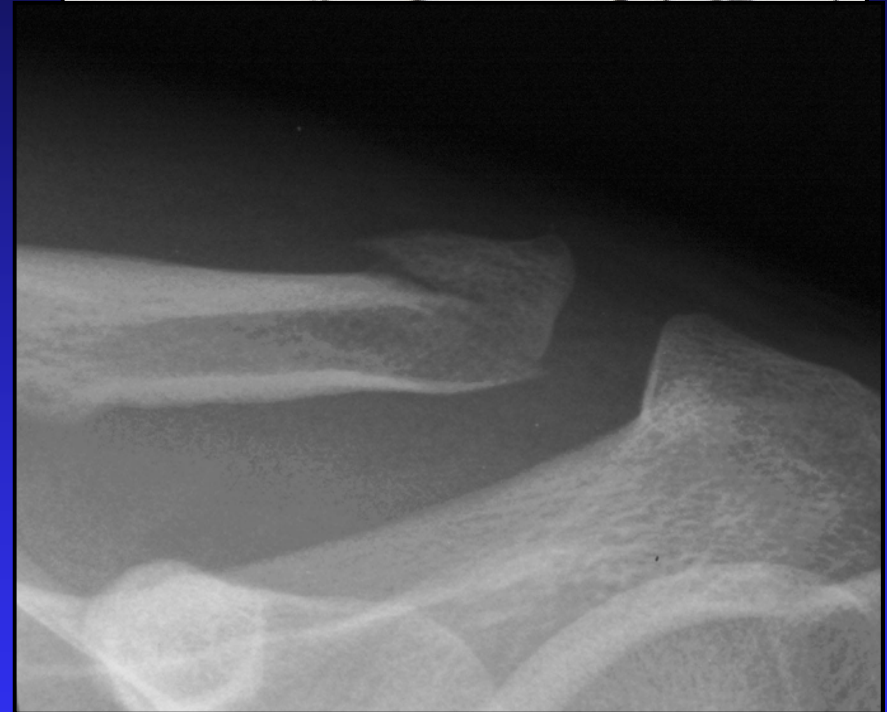

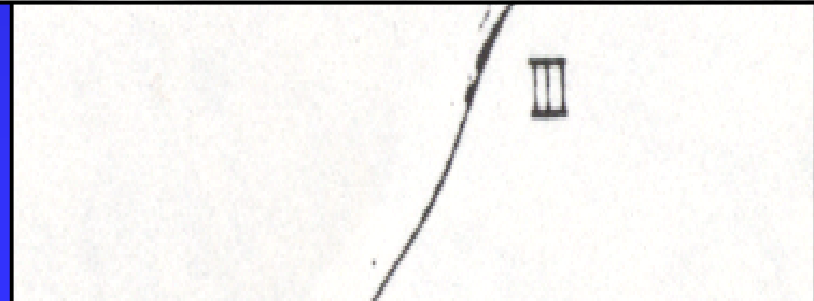

Common Shoulder Disorders

- SC dislocation
- Clavicle fracture
- AC sprain
- AC osteolysis
- Impingement
- Instability
- Subluxation and dislocation
- Labral tear
- Bicipital tendinitis
- Adhesive capsulitis
- Referred pain

AC sprain

- 6 types, I, II, III most common in sports
- AC and CC (trapezoid/conoid) ligaments



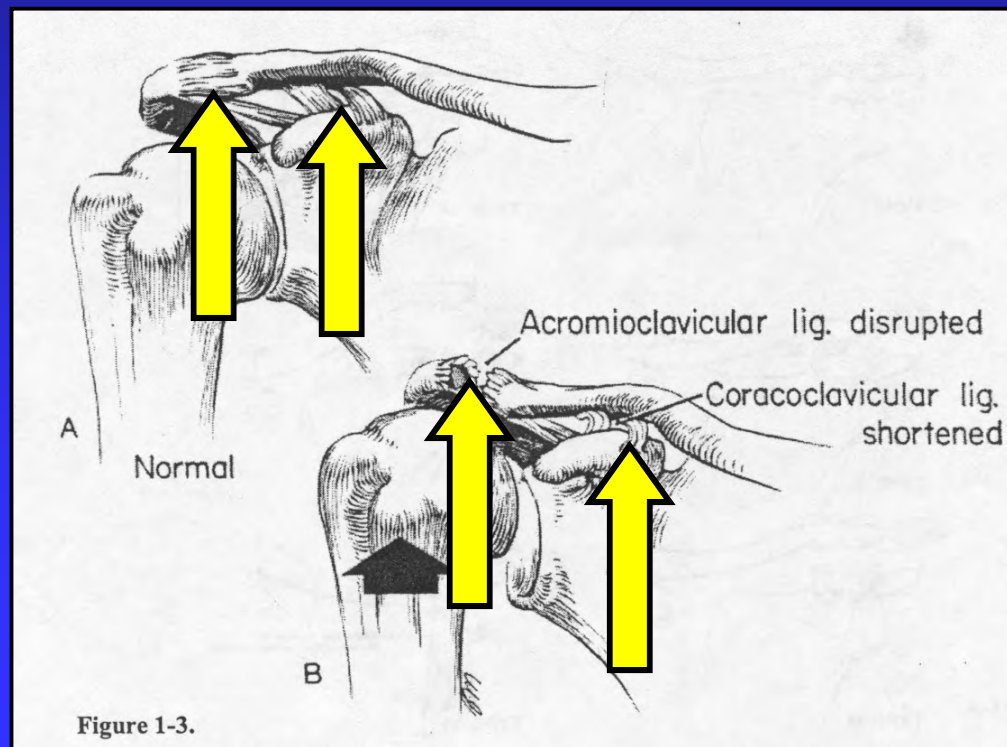

AC sprain

- 6 types, I, II, III most common in sports
- AC and CC (trapezoid/conoid) ligaments



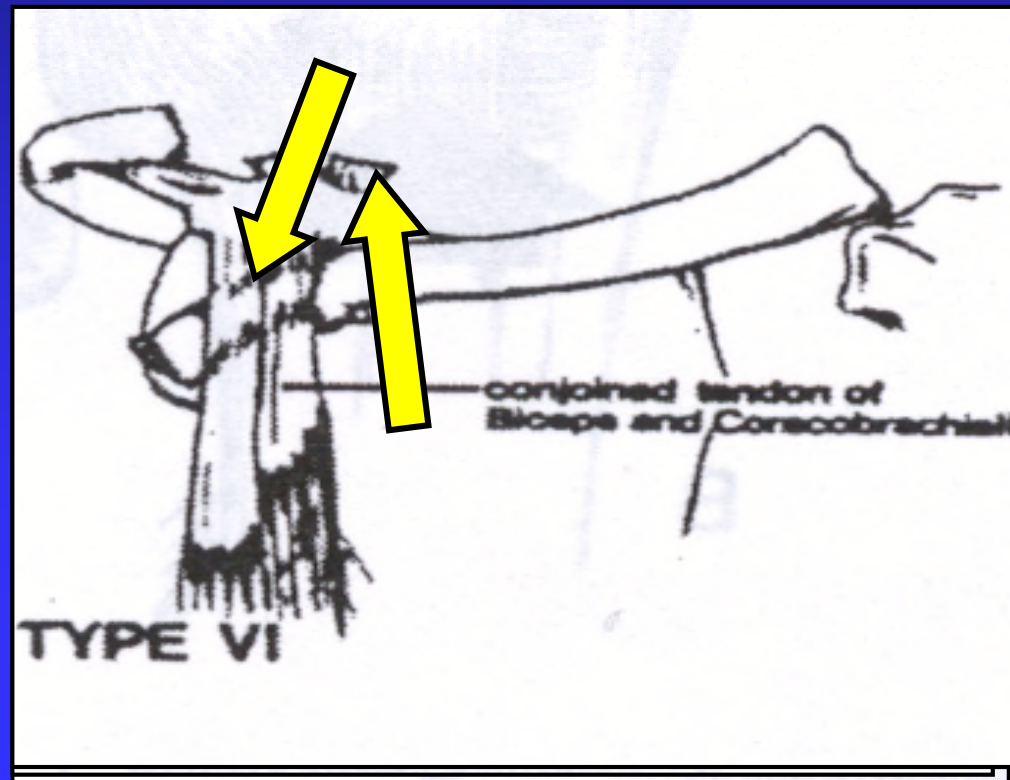

AC sprain

- Fall on point of adducted shoulder or outstretched hand, direct trauma
- Sling, ice, analgesics, strap, injection, Kenny-Howard sling
- Surgery for IV, V, VI, and maybe III



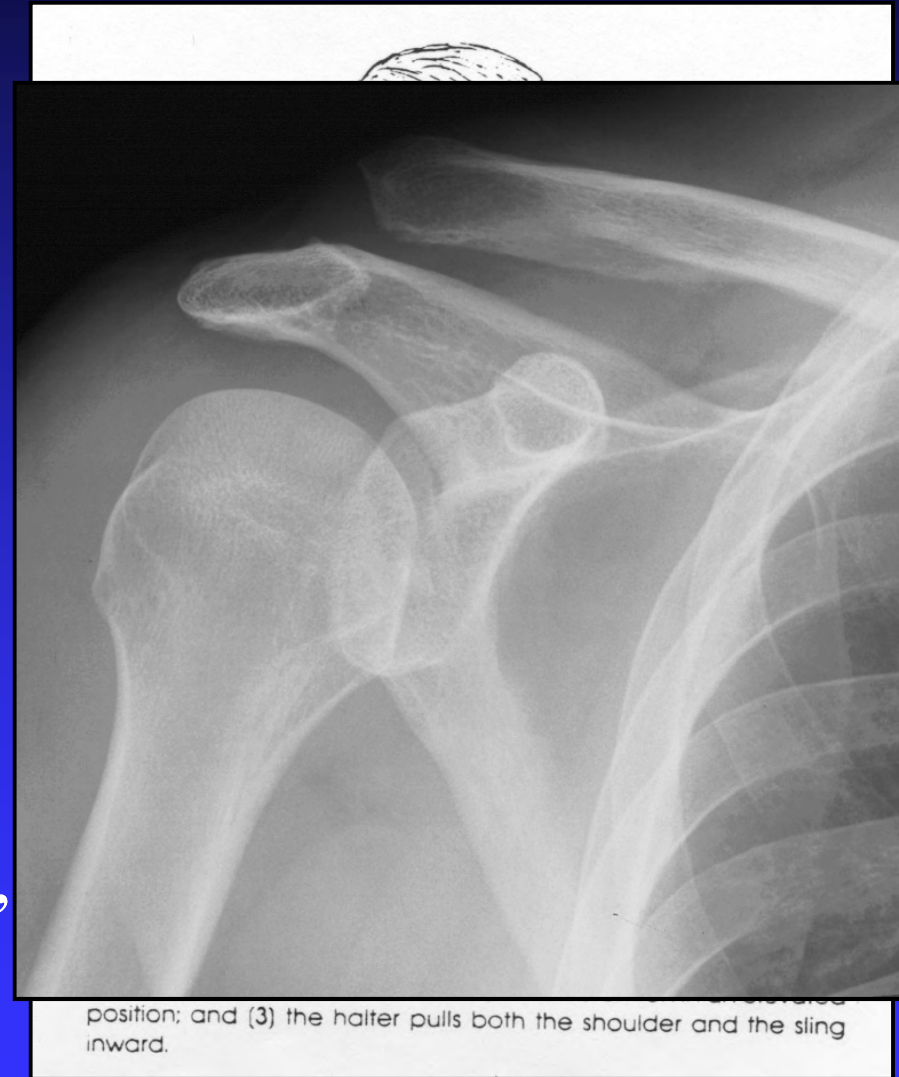

AC joint osteolysis

- Weightlifters
- Localized shoulder pain
- Swelling, deformity, tenderness
- Impingement signs
- Rest, ice, analgesics
- Injection
- Surgical excision

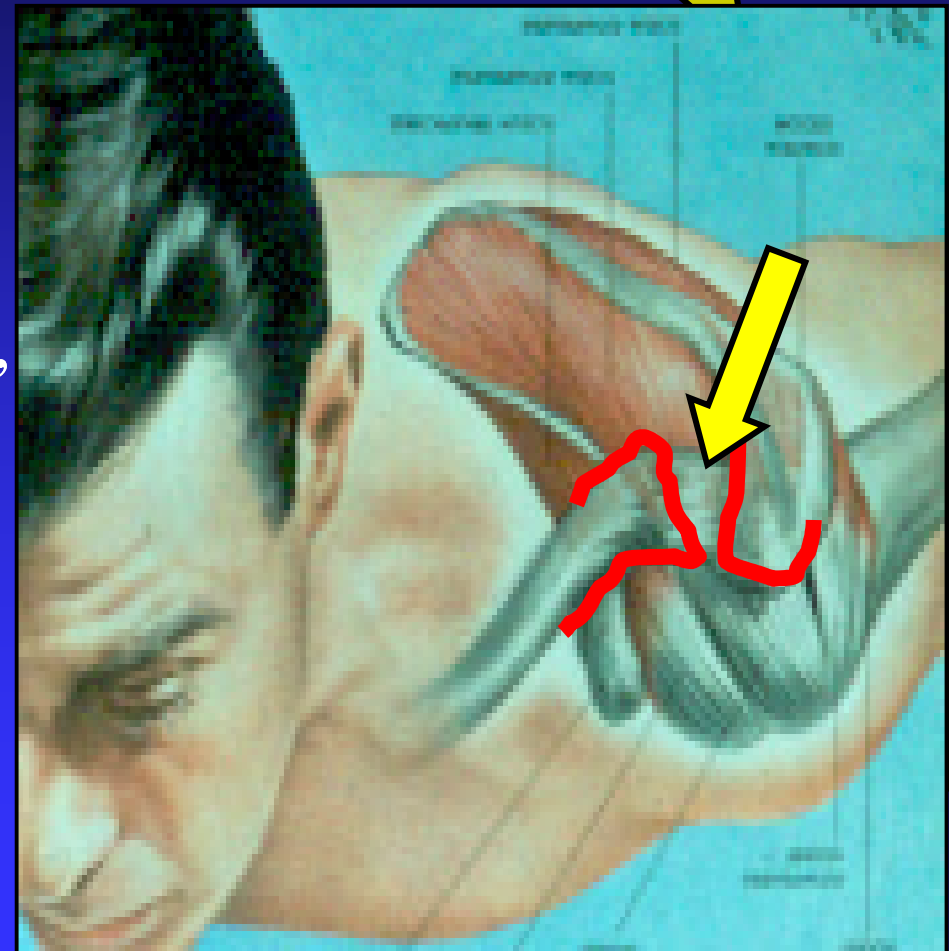

Common Shoulder Disorders

- SC dislocation
- Clavicle fracture
- AC sprain
- AC osteolysis
- Impingement
- Instability
- Subluxation and dislocation
- Labral tear
- Bicipital tendinitis
- Adhesive capsulitis
- Referred pain

Impingement

- Beware of instability in younger athlete
- Positional pain, night pain
- Rest, ice, analgesics
- Rehab exercises



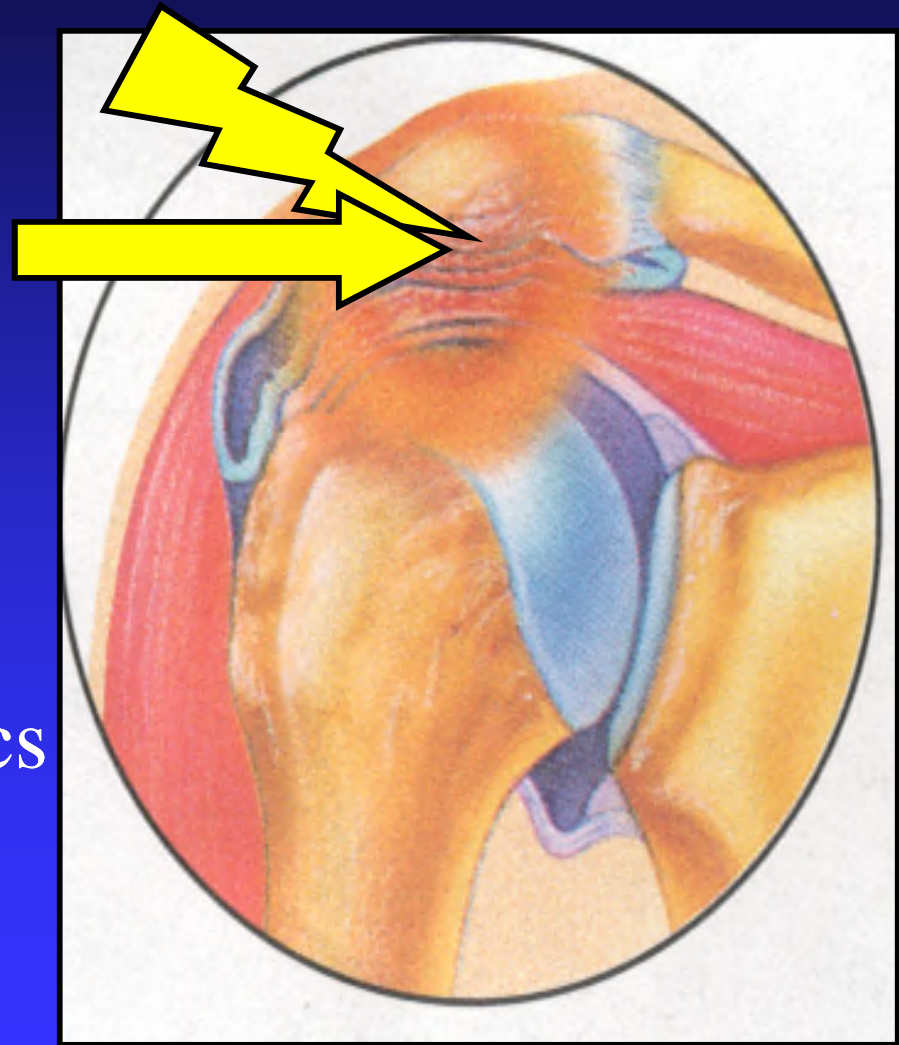

Impingement

- Kinetic chain
- Injections
- Modify activity
- Nerve entrapment
- MRI/msk US
- Beware RC tear
- May require surgery



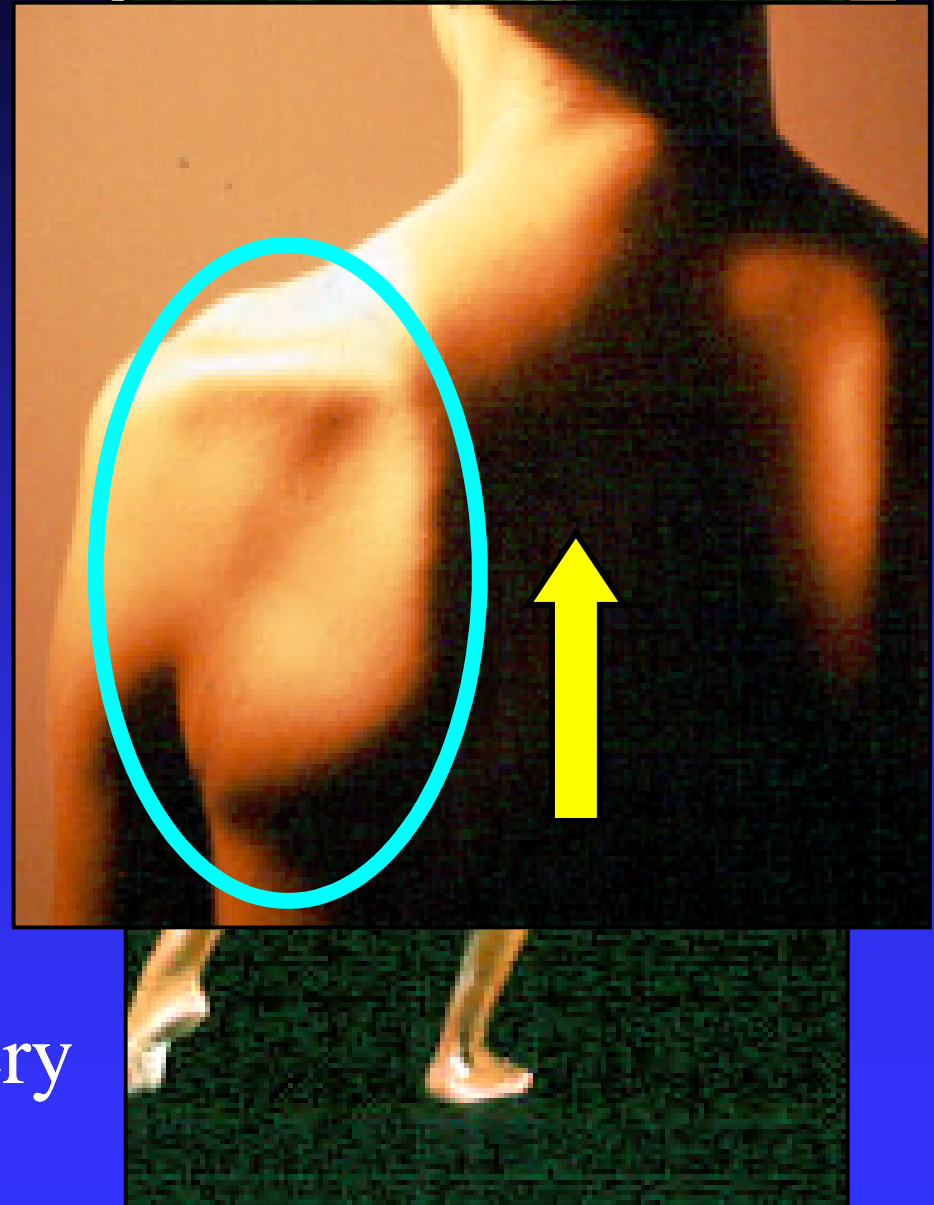

Impingement

- Kinetic chain
- Injections
- Modify activity
- Nerve entrapment
- MRI/msk US
- Beware RC tear
- May require surgery



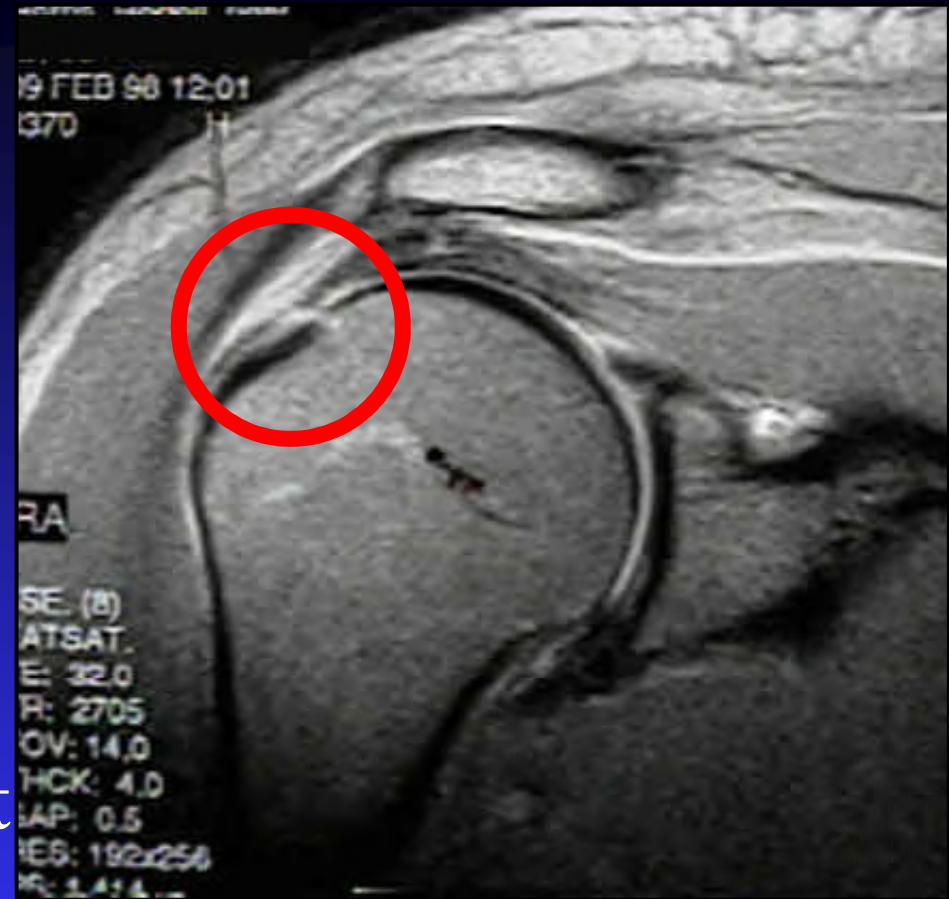

Common Shoulder Disorders

- SC dislocation
- Clavicle fracture
- AC sprain
- AC osteolysis
- Impingement
- Instability
- Subluxation and dislocation
- Labral tear
- Bicipital tendinitis
- Adhesive capsulitis
- Referred pain

Instability

- Anterior, posterior, inferior, MDI
- Pain during specific range of motion
- Dead arm
- Sulcus sign
- Apprehension



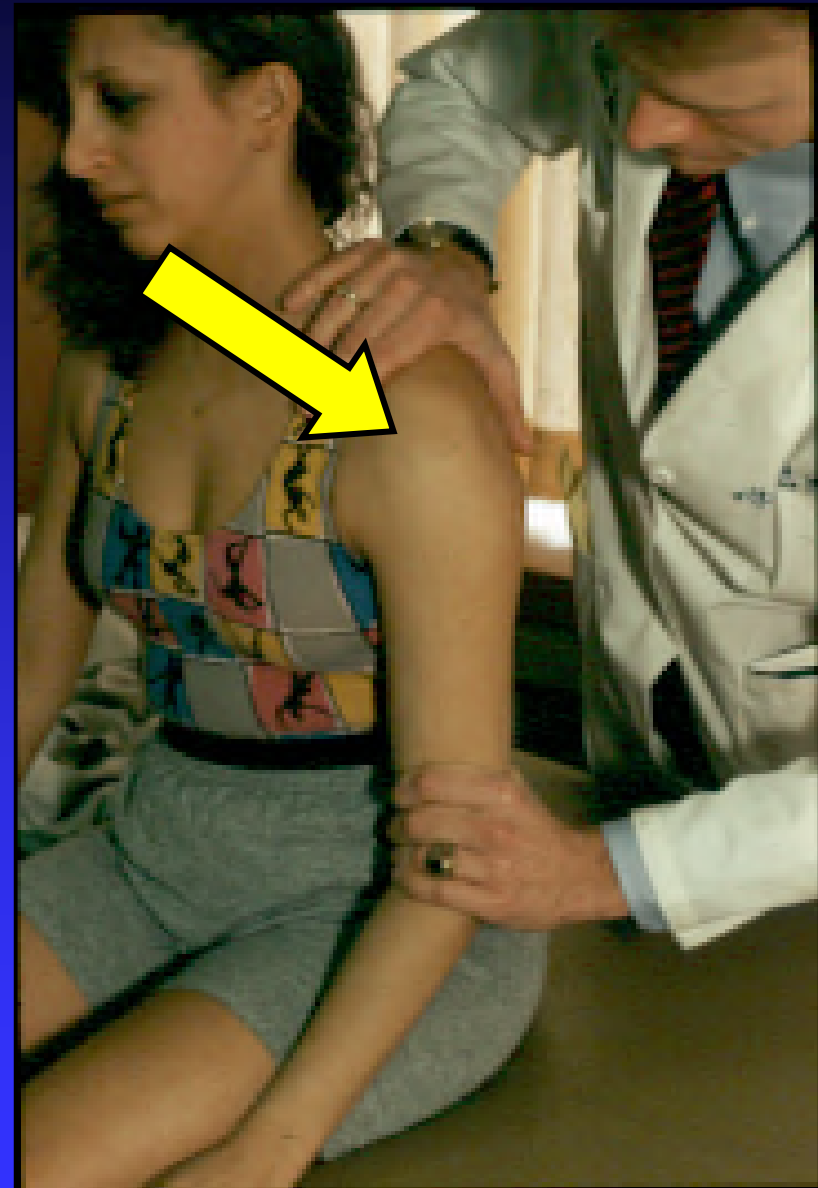

Instability

- Individualized treatment
 - ◆ severity of symptoms
 - ◆ direction(s)
 - ◆ age and activity level
 - ◆ etiology
 - ◆ timing



Instability

- Rest, ice, analgesics
- Rehab exercises
- Posture
- Brace
- Traumatic often need surgery
- Atraumatic may require surgery



Common Shoulder Disorders

- SC dislocation
- Clavicle fracture
- AC sprain
- AC osteolysis
- Impingement
- Instability
- Subluxation and dislocation
- Labral tear
- Bicipital tendinitis
- Adhesive capsulitis
- Referred pain

Subluxation and dislocation

- Check NV status
- Relocation
 - ◆ axial traction and ER for anterior
 - ◆ axial traction and IR for posterior
- Sling for comfort
- ER brace *Itio, et al*





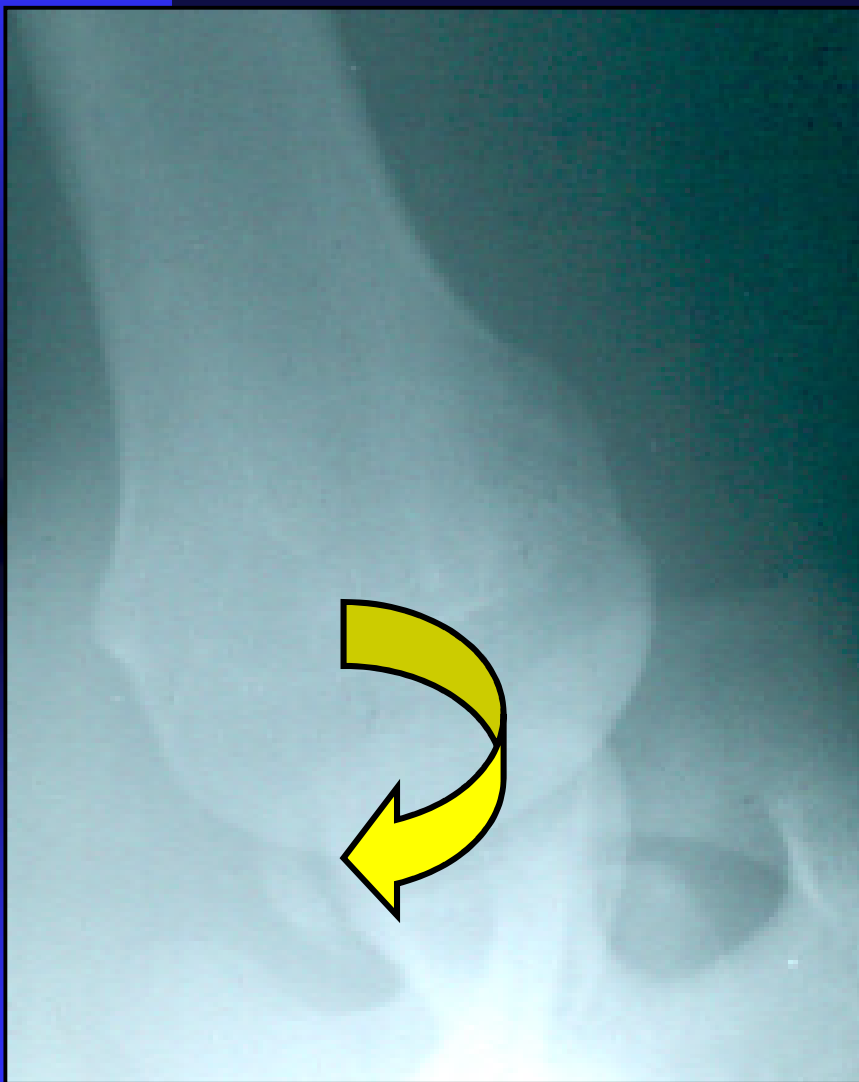

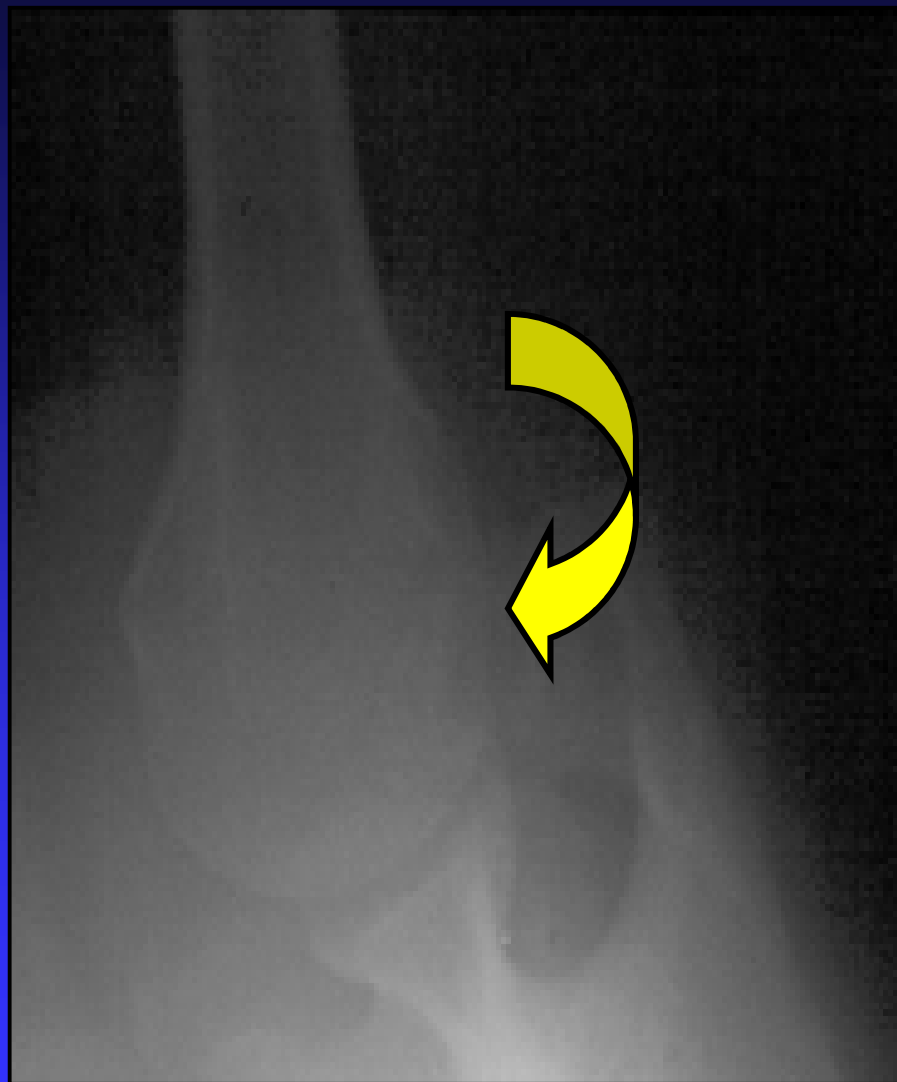

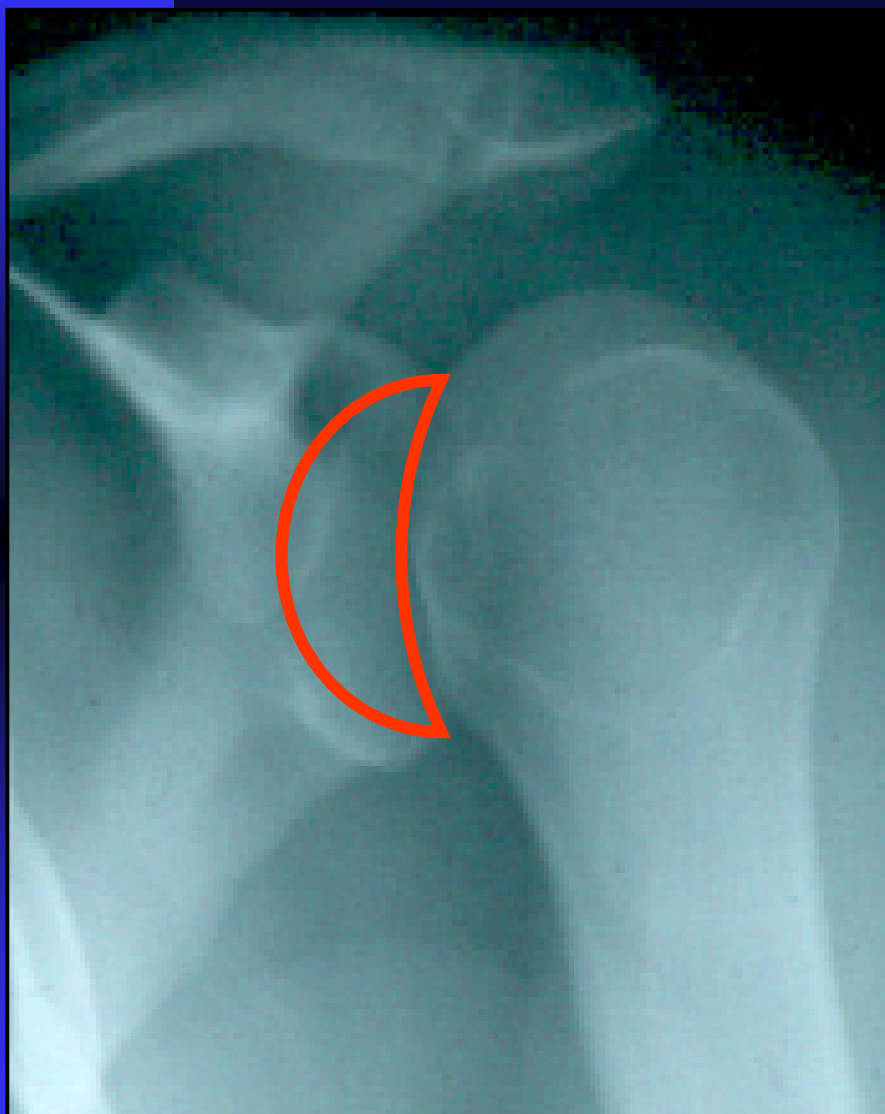

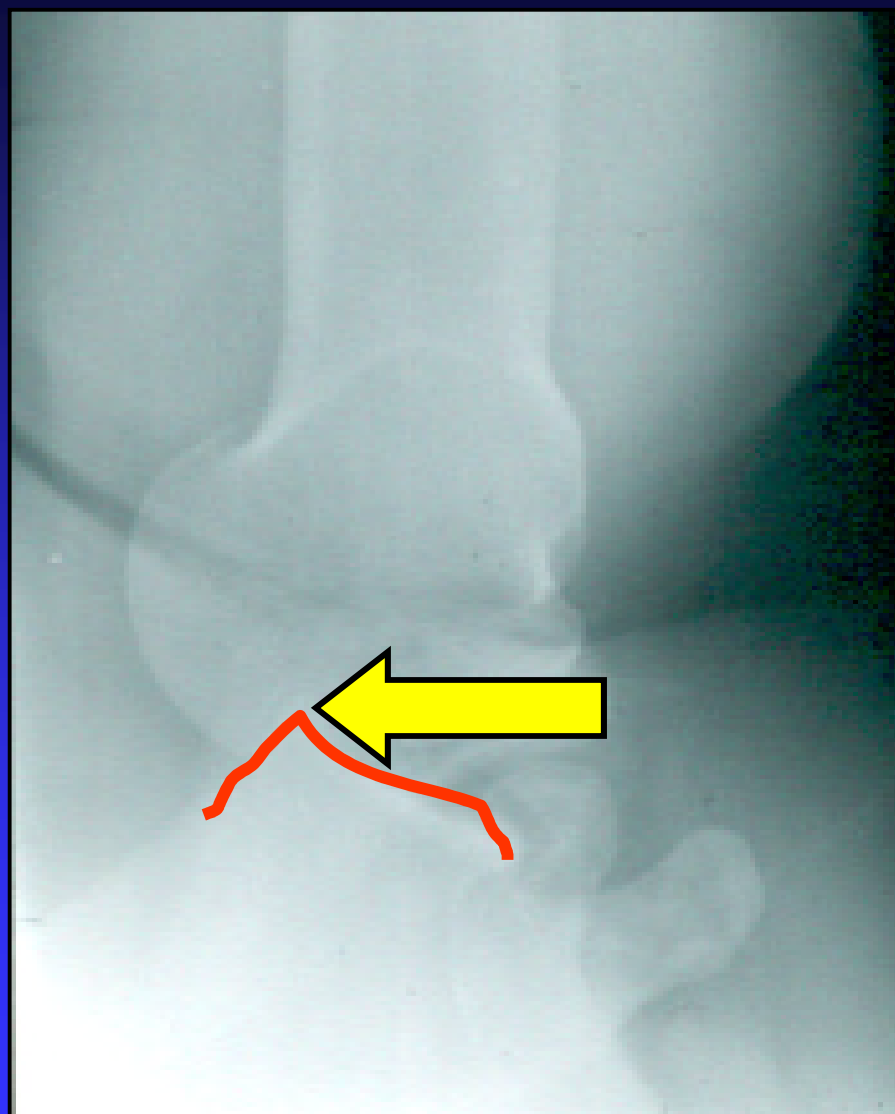

Subluxation and dislocation



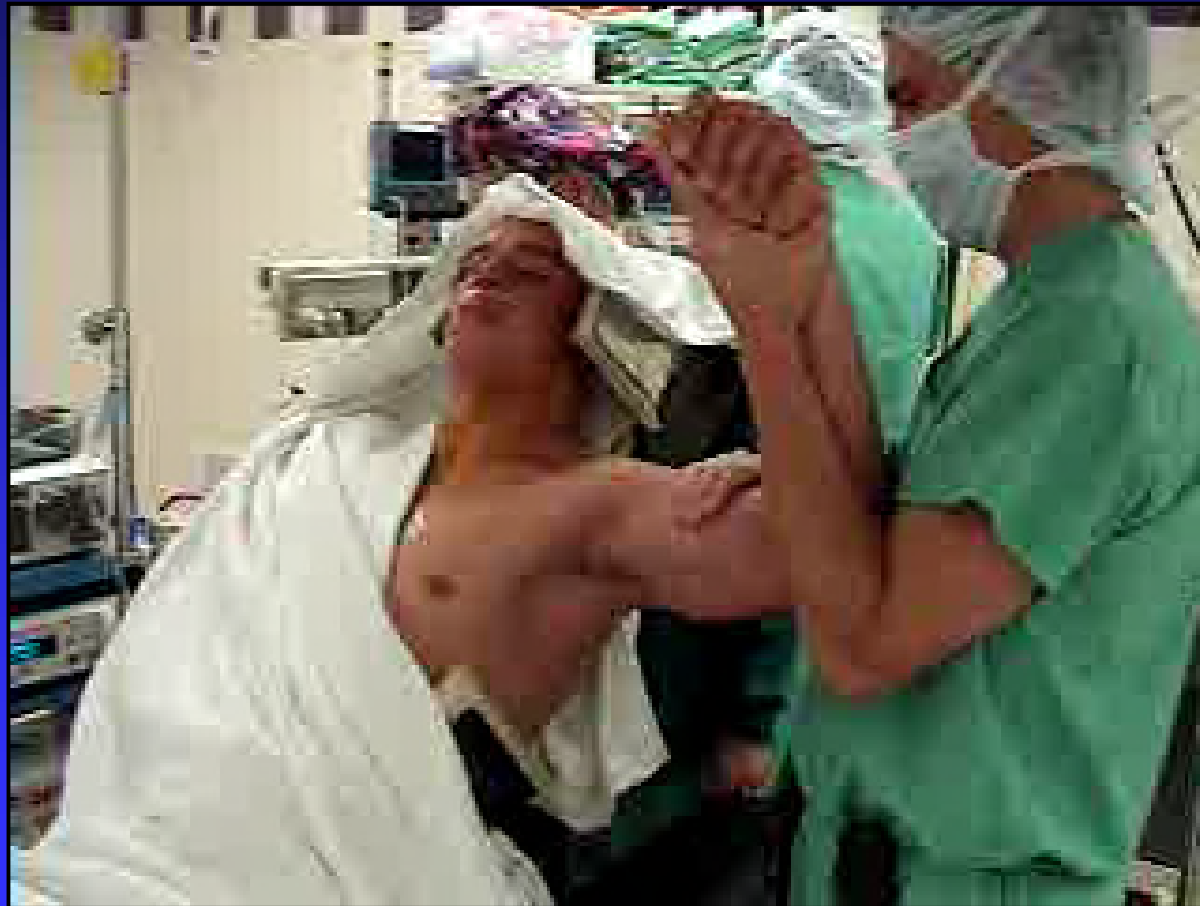

Subluxation and dislocation

- Ice, analgesics
- Individualize treatment
- High recurrence rate < 20
- Rehabilitation exercises
- Brace
- Activity modification
- Often operate after first dislocation



Common Shoulder Disorders

- SC dislocation
- Clavicle fracture
- AC sprain
- AC osteolysis
- Impingement
- Instability
- Subluxation and dislocation
- Labral tear
- Bicipital tendinitis
- Adhesive capsulitis
- Referred pain

Labral tear

- Positional pain, pop, instability
- Throwers + lifters
- Impingement signs
- O'Brien's
- MR arthrogram
- Conservative vs Surgical treatment

Type II



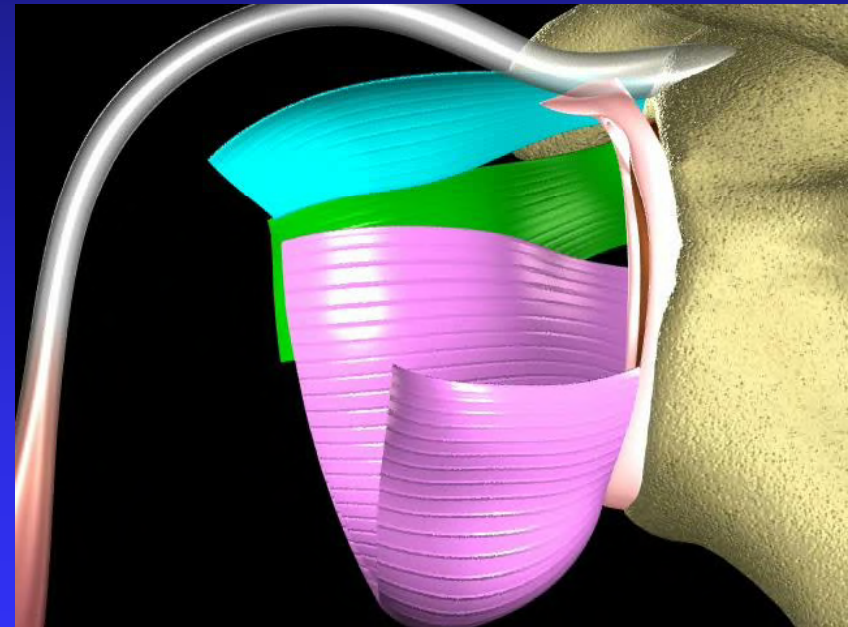

Labral tear

- Positional pain, pop, instability
- Throwers + lifters
- Impingement signs
- O'Brien's
- MR arthrogram
- Conservative vs Surgical treatment

Type IV



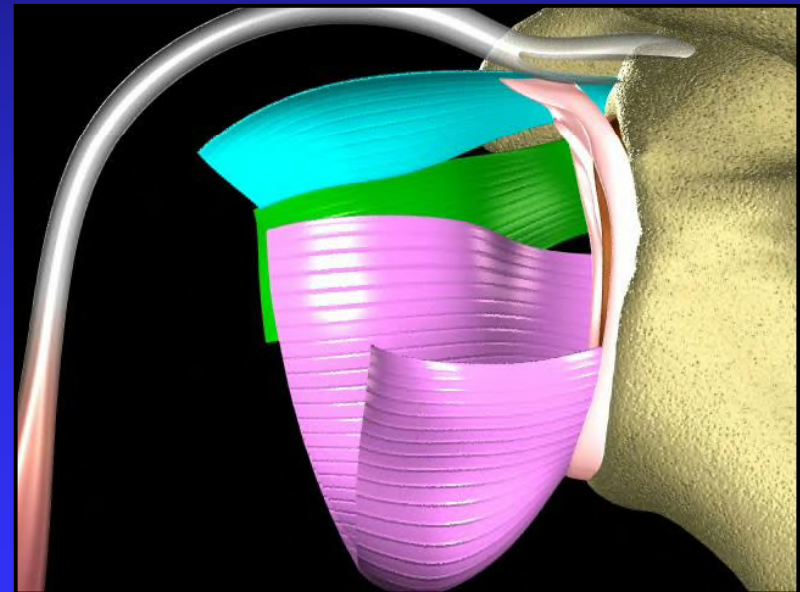

Labral tear

- Positional pain, pop, instability
- Throwers + lifters
- Impingement signs
- O'Brien's
- MR arthrogram
- Conservative vs Surgical treatment

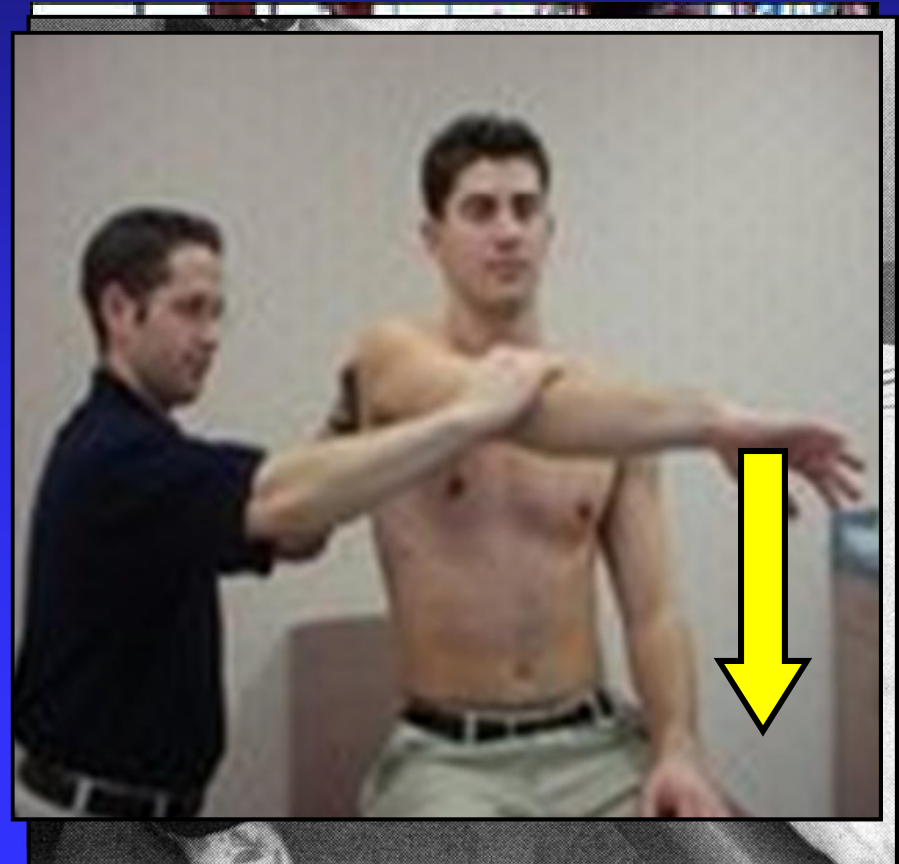

Labral tear

- Positional pain, pop, instability
- Throwers + lifters
- Impingement signs
- O'Brien's
- MR arthrogram
- Conservative vs Surgical treatment



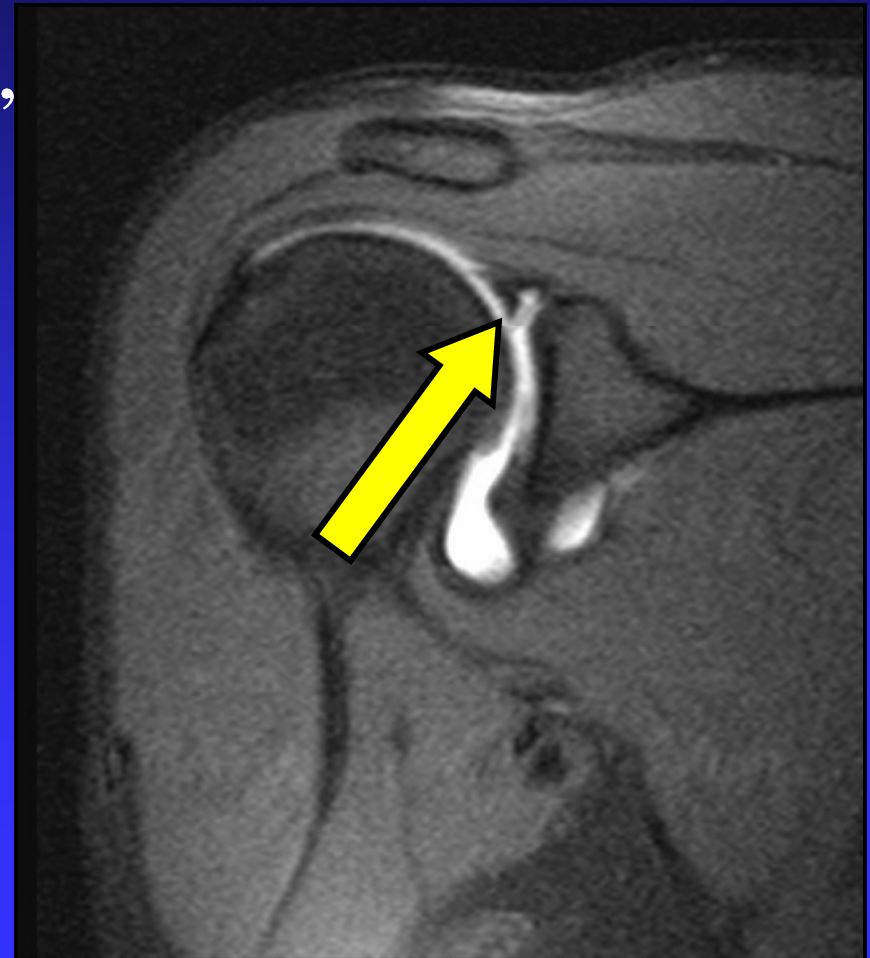

Labral tear



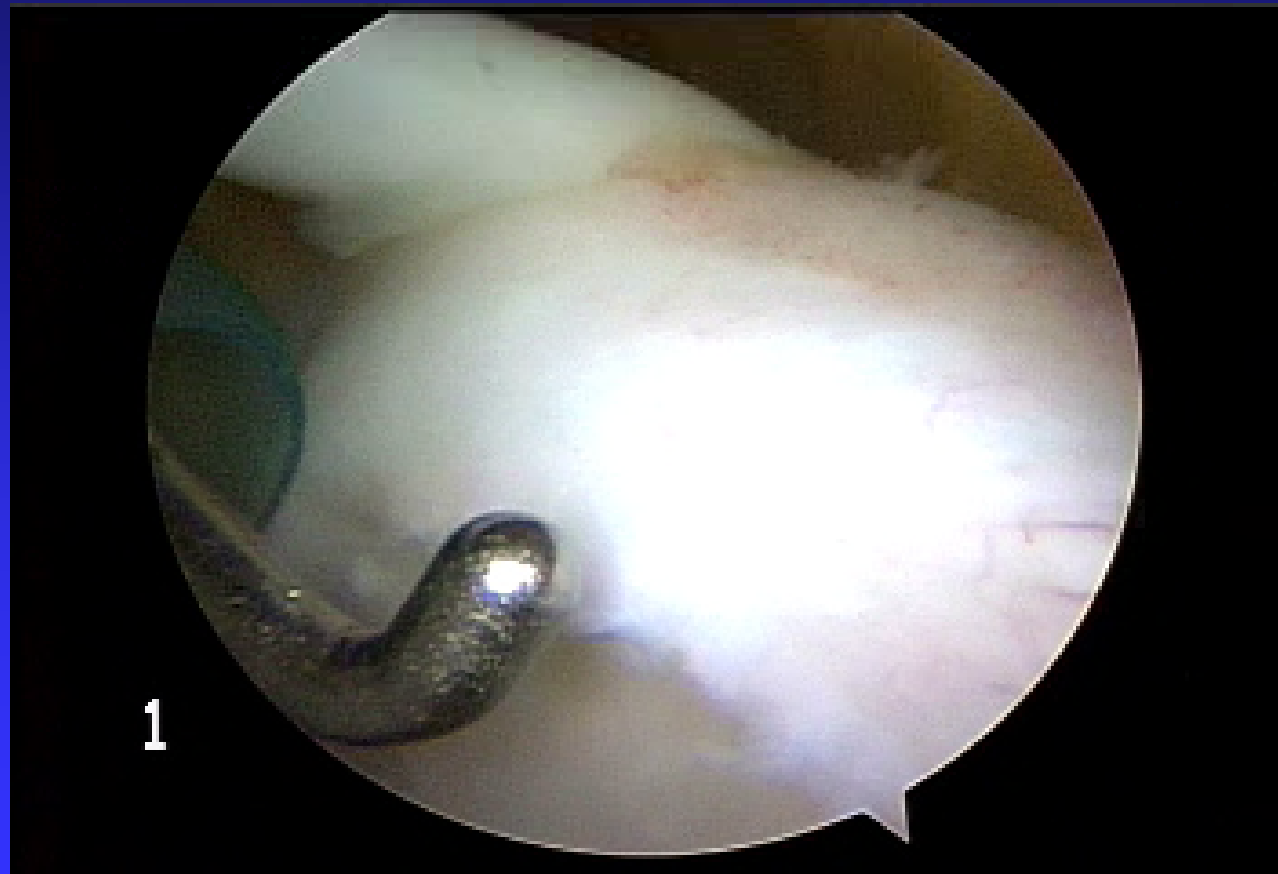

Labral tear

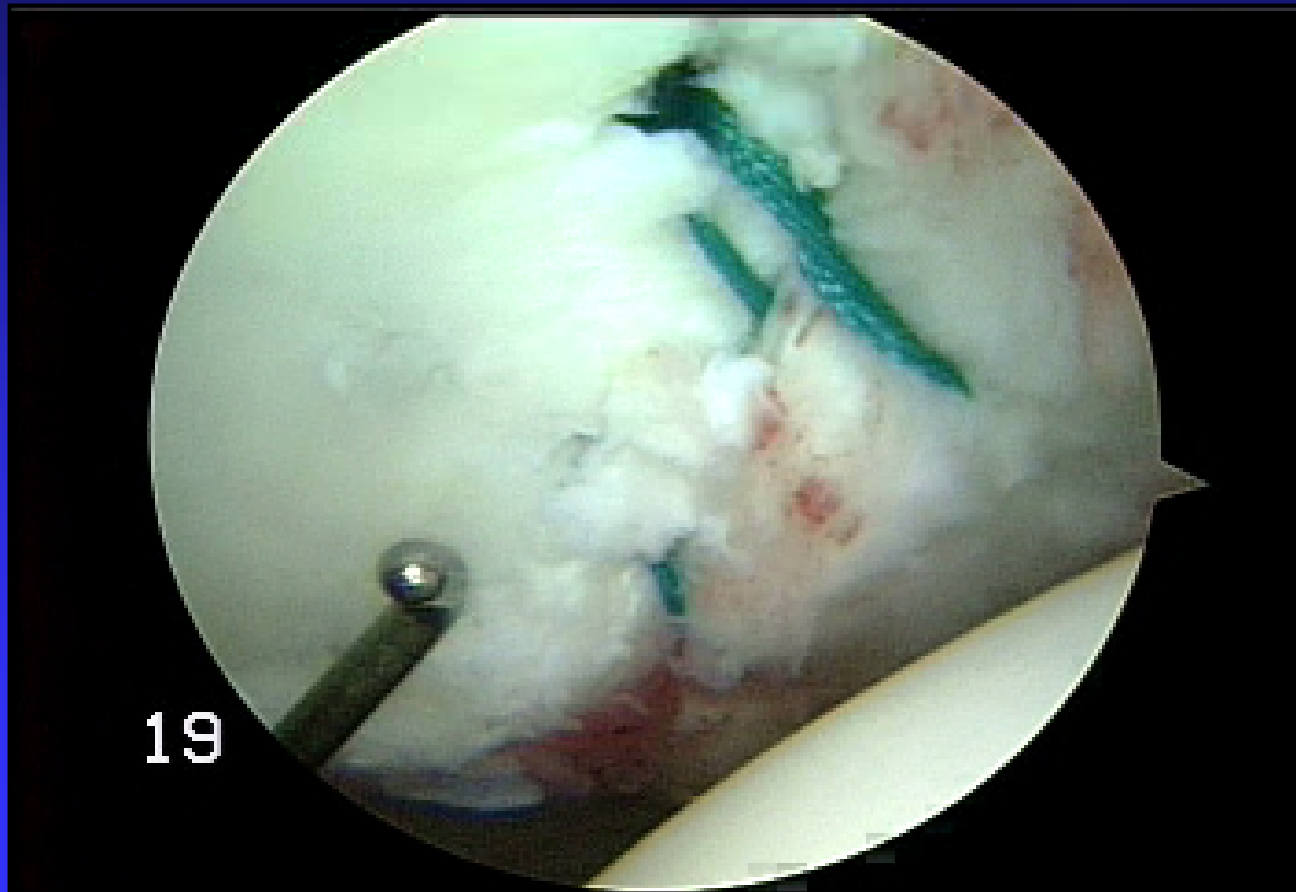

Common Shoulder Disorders

- SC dislocation
- Clavicle fracture
- AC sprain
- AC osteolysis
- Impingement
- Instability
- Subluxation and dislocation
- Labral tear
- Bicipital tendinitis
- Adhesive capsulitis
- Referred pain

Bicipital tendinitis

- Anterior pain with flexion and supination
- Instability, SLAP, impingement
- Tender bicipital groove, + speed



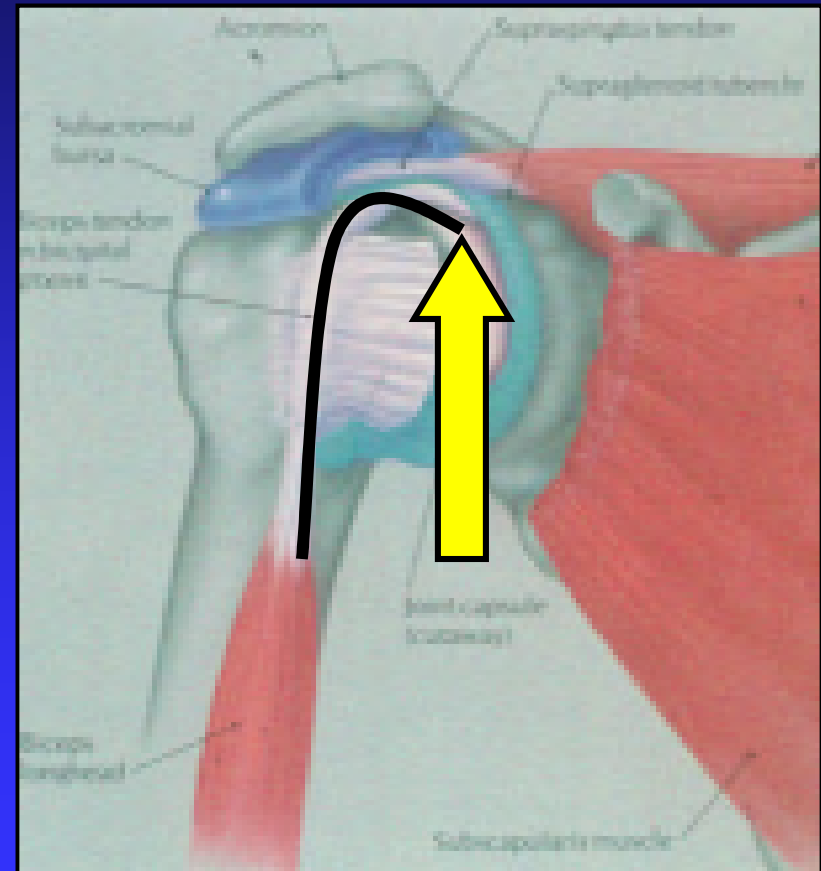

Bicipital tendinitis

- Treat as impingement
- Modalities
- Injection
- Pain free after rupture



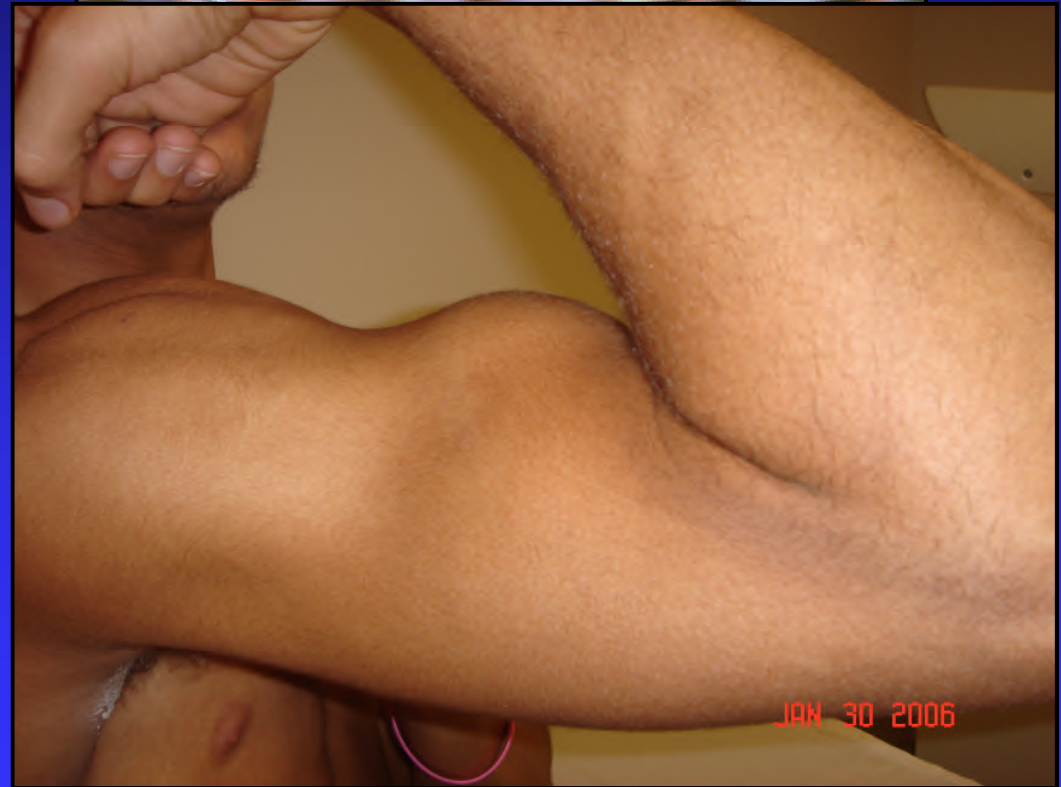

Common Shoulder Disorders

- SC dislocation
- Clavicle fracture
- AC sprain
- AC osteolysis
- Impingement
- Instability
- Subluxation and dislocation
- Labral tear
- Bicipital tendinitis
- Adhesive capsulitis
- Referred pain

Adhesive capsulitis

- 40-60 year old females
- May be traumatic or atraumatic
- Pain, freeze, thaw
- Loss of active and passive motion



Adhesive capsulitis

- May have severe, mild, or no pain
- Moist heat
- Modalities
- Analgesics
- ROM exercises
- PRE



Adhesive capsulitis

- Cortisone injection in inflammatory phase
- High volume arthrogram
- Manipulation
- Educate patient
- Be patient



Common Shoulder Disorders

- SC dislocation
- Clavicle fracture
- AC sprain
- AC osteolysis
- Impingement
- Instability
- Subluxation and dislocation
- Labral tear
- Bicipital tendinitis
- Adhesive capsulitis
- Referred pain

Referred pain

- Cervical
- Upper extremity
- Brachial plexus
- Cardiac disease
- Pulmonary disease
- GI, diaphragmatic
- Splenic
- Malignancies



Thank You

